Dislocation of knee خلع الركبة

الدكتور ياسر اسكندر





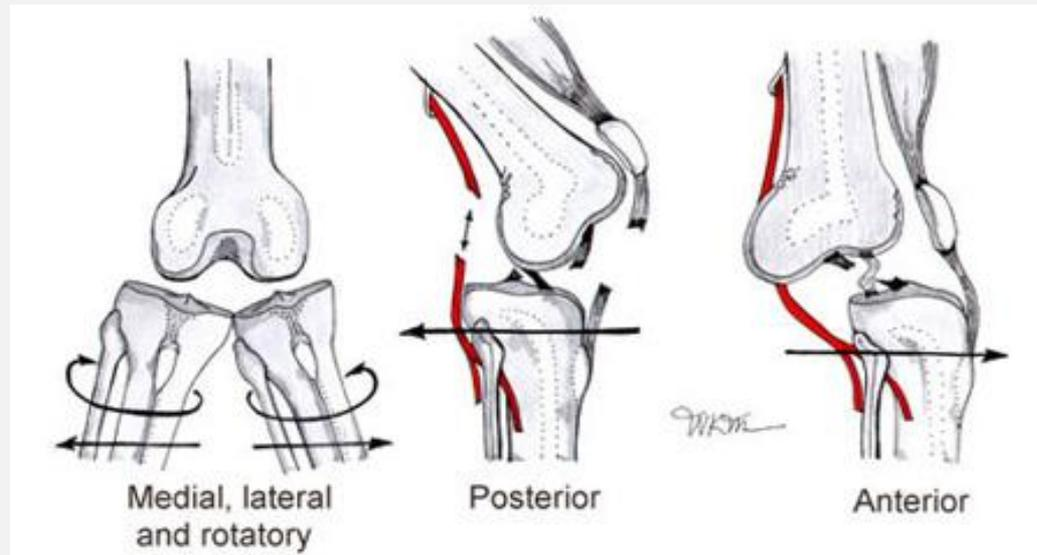

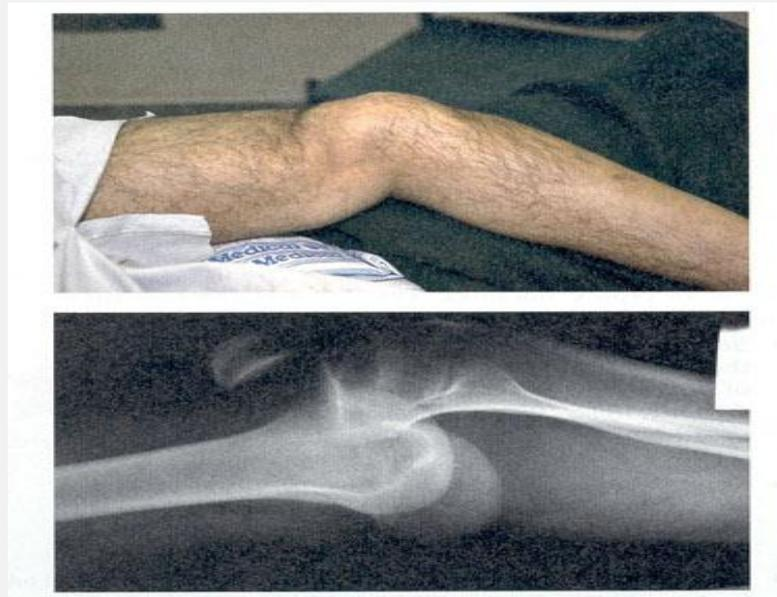

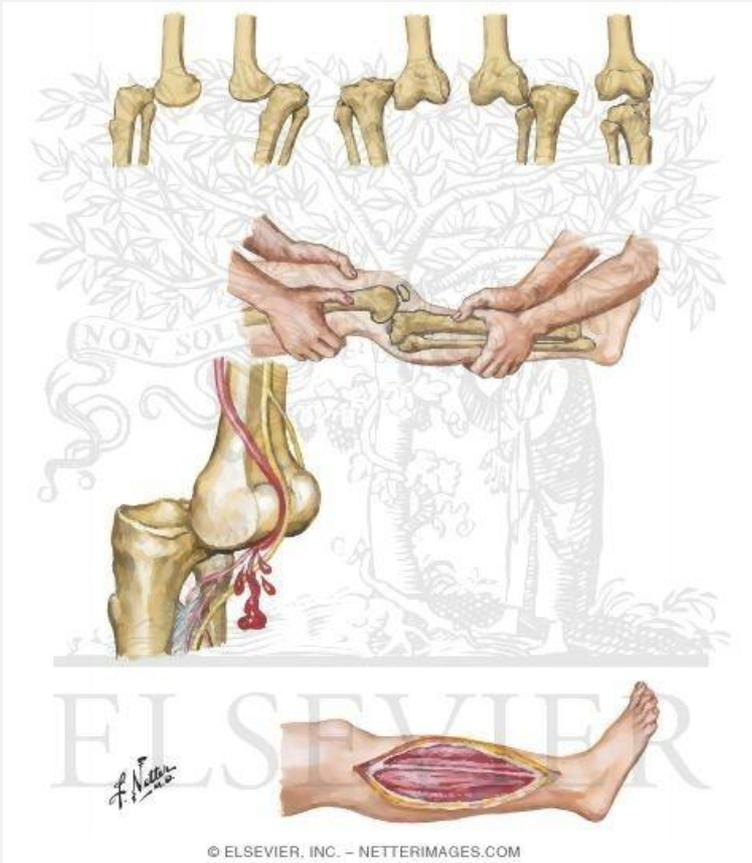

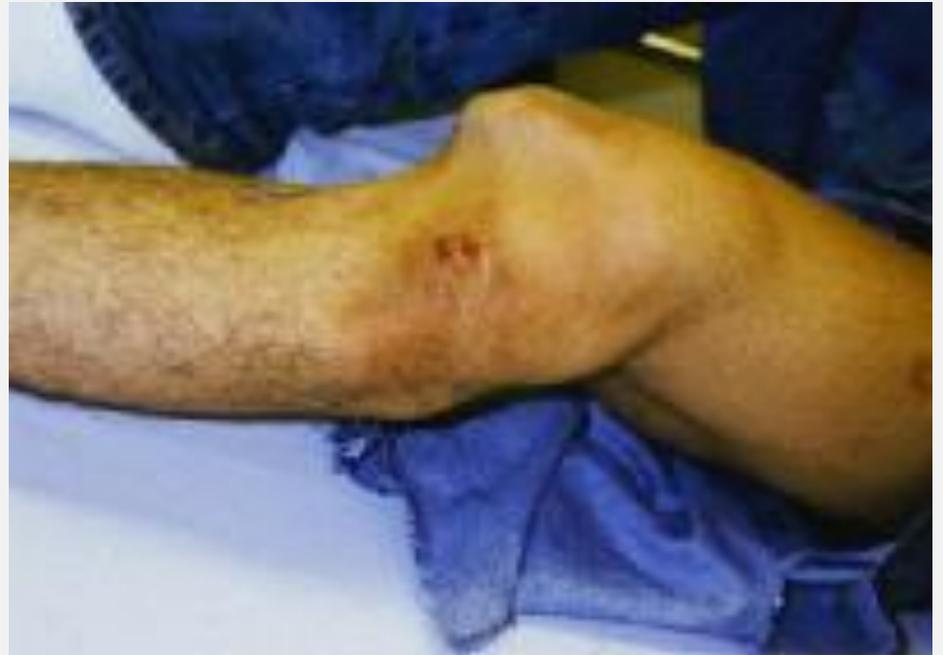

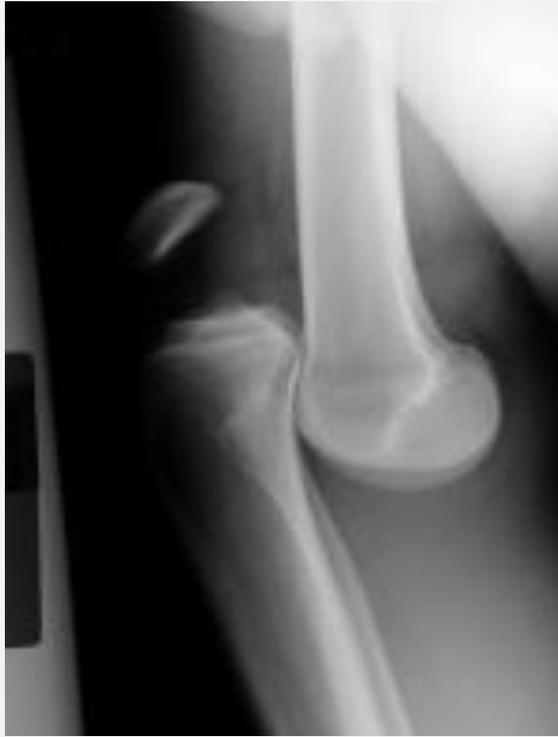

خلع الداغصة

أسباب خلع الداغصة المتكرر (الناكس):

1. رخاوة أربطة مفصل الركبة.
2. روح الركبة (Valgus).
3. التلم بين اللقمتين الفخزيتين قليل العمق مع نقص نمو اللقمة الوحشية للفخذ.



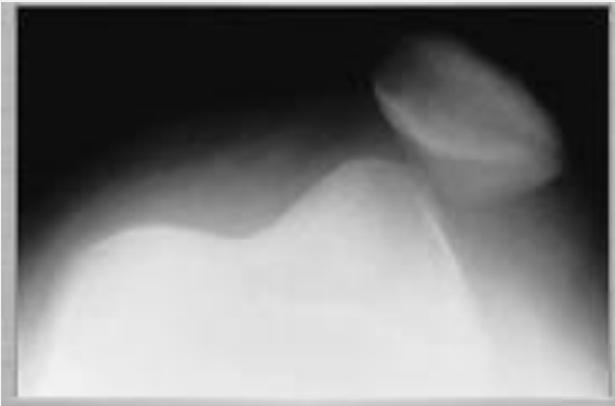

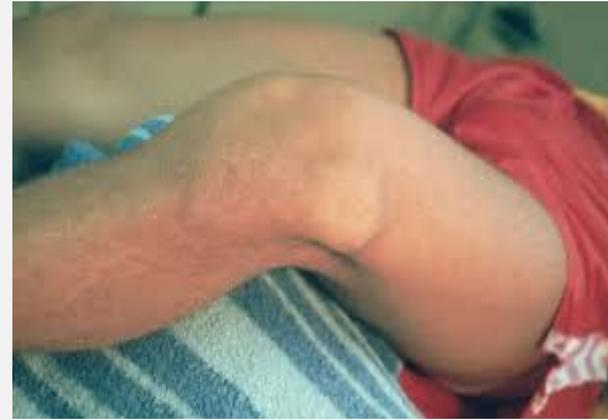

محاضرات عظمية

العلاج جراحي (نقل الارتكاز السفلي لحدبة الظنوب نحو الأنسي والأسفل)



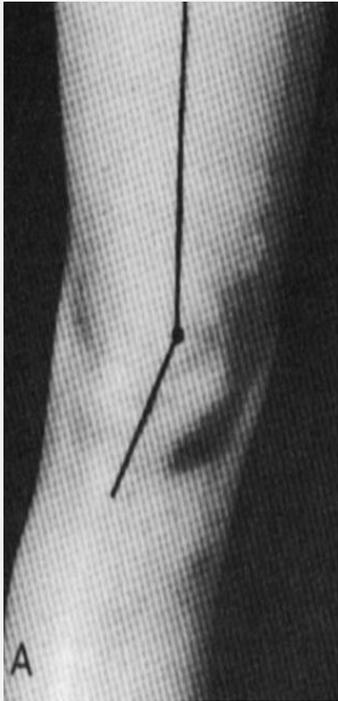

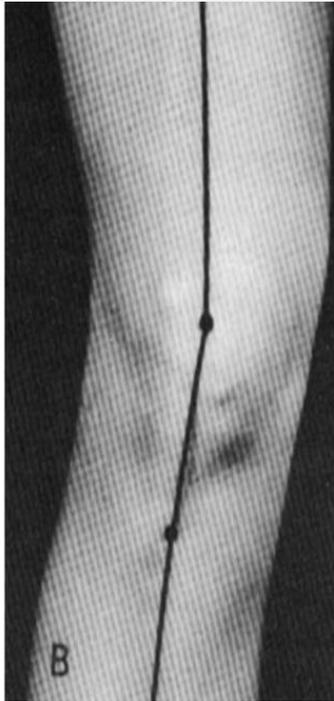

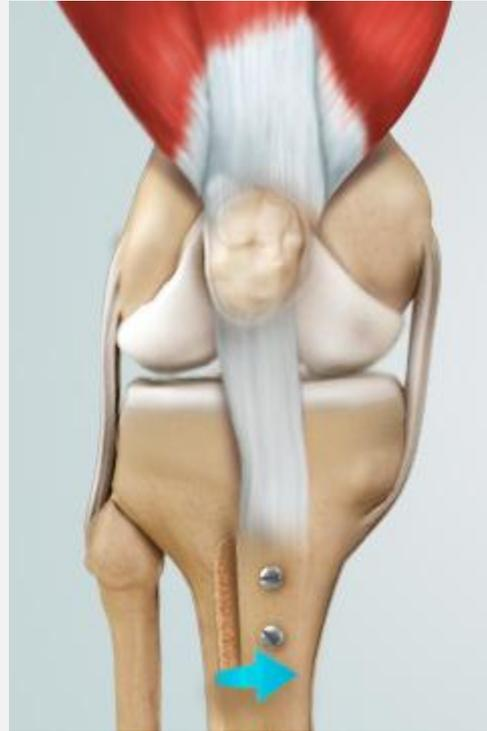

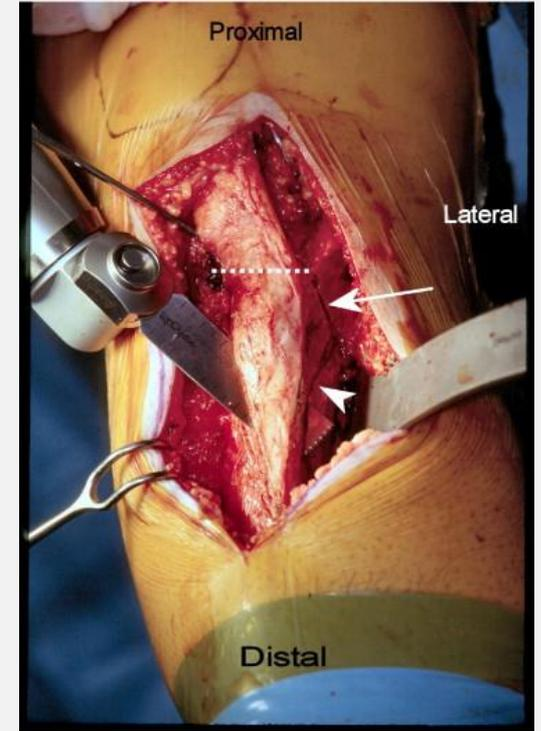

تمزق الرباط الجانبي الأنسي والوحشي للركبة

Medial and lateral ligament injuries



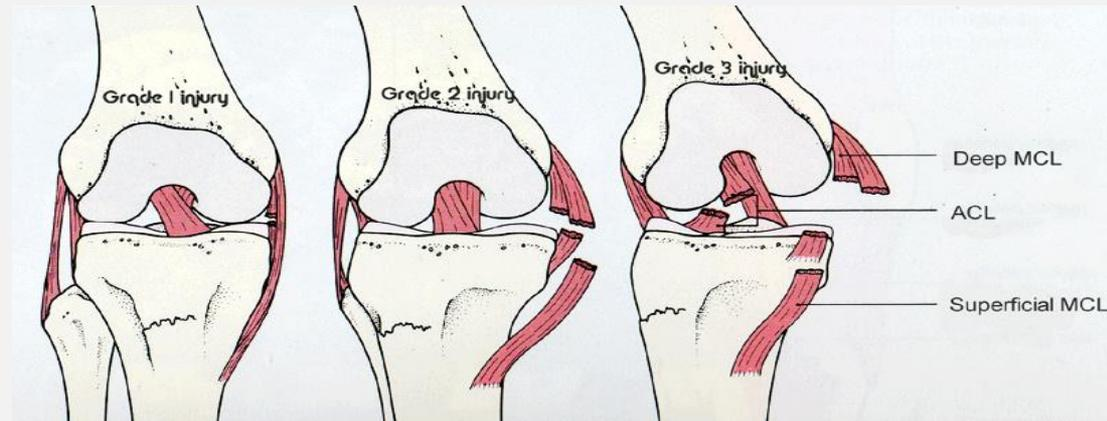

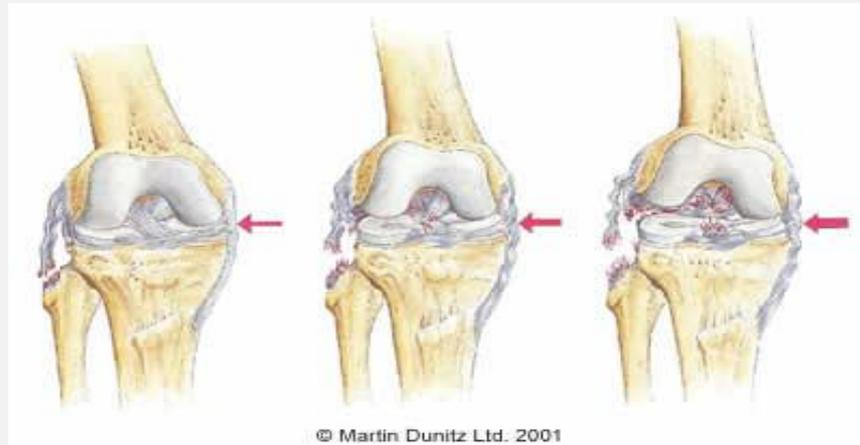

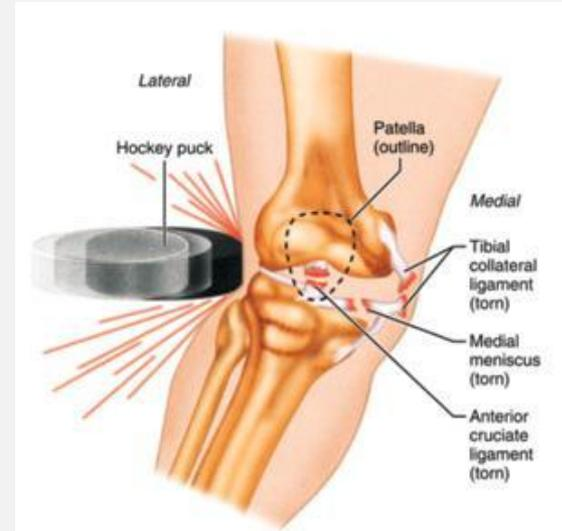

Anterior and posterior cruciate injuries

- تمزق الرباط المتصالب الأمامي والخلفي



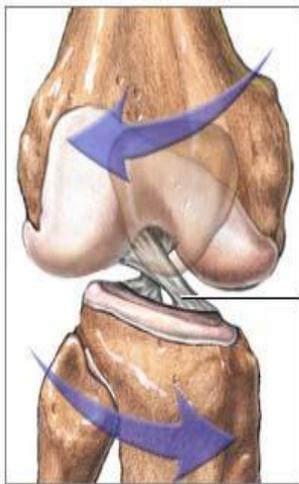

ACL injuries occur when bones of the leg twist in opposite directions under full body weight

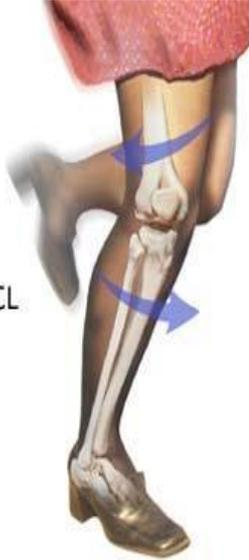

ADAM.

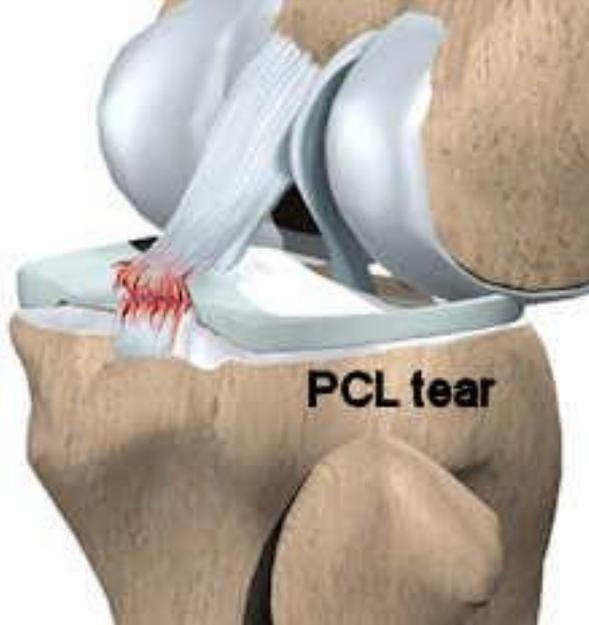

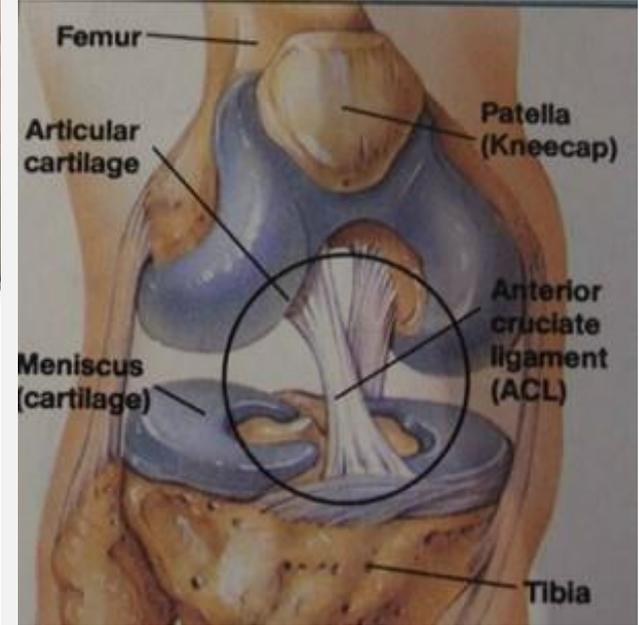

Ligamento cruciforme anterior desgarrado







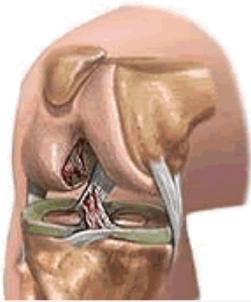

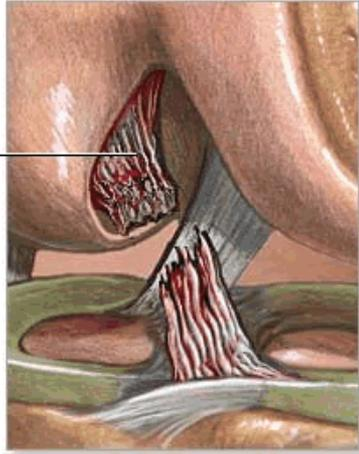

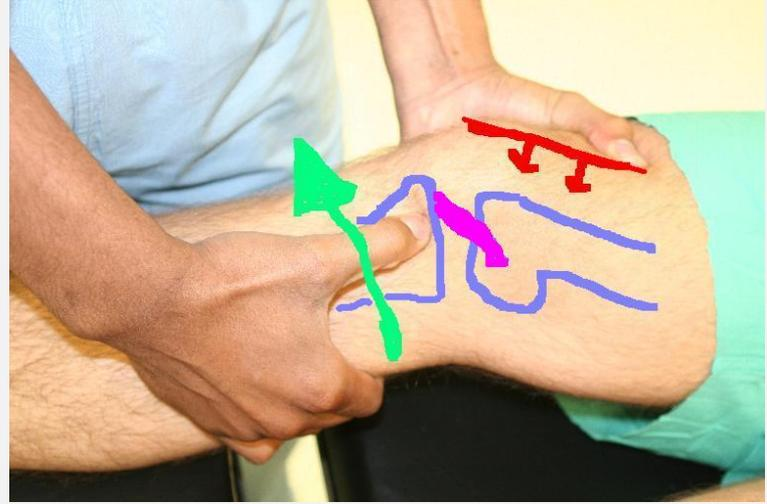

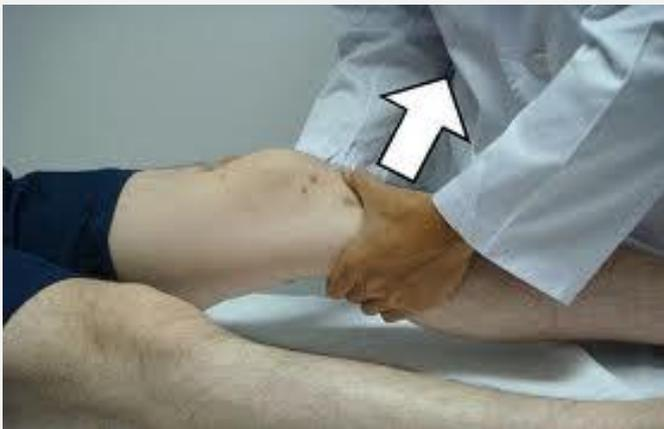

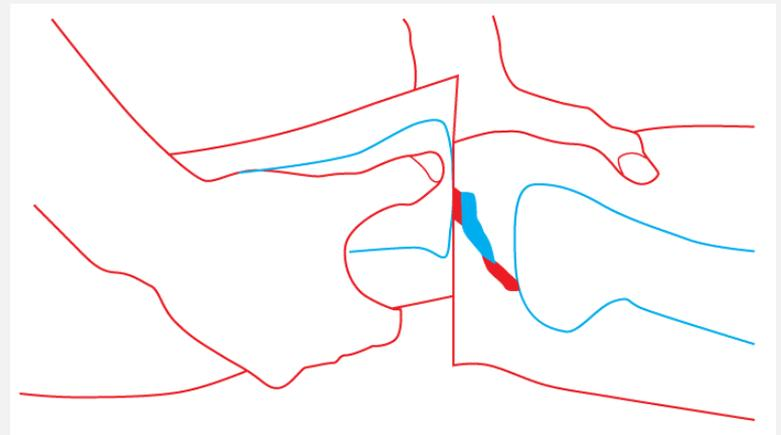

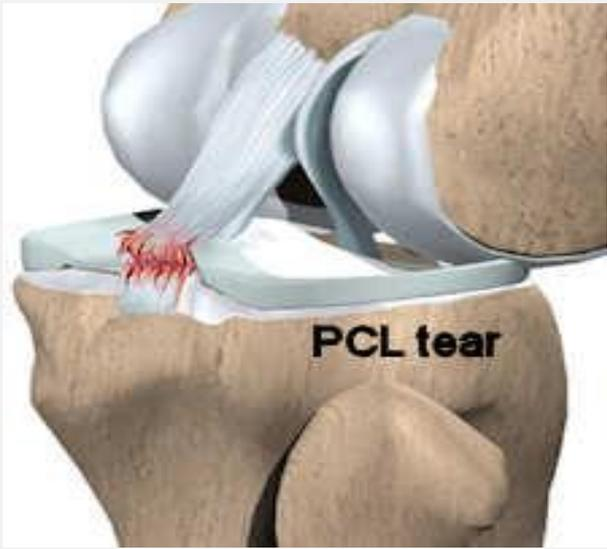

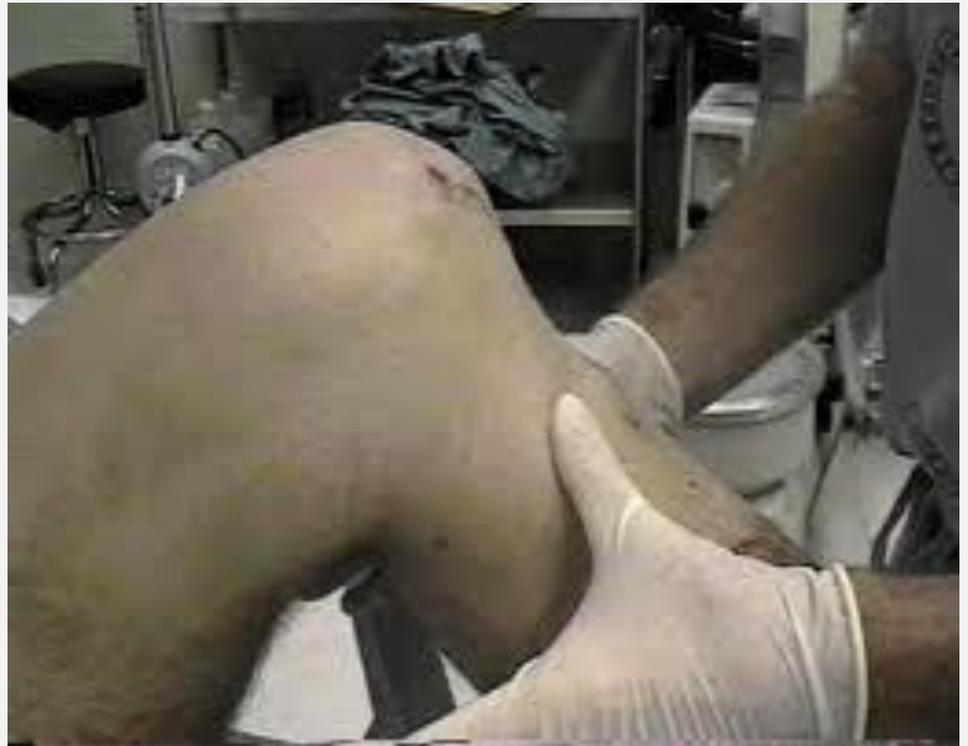

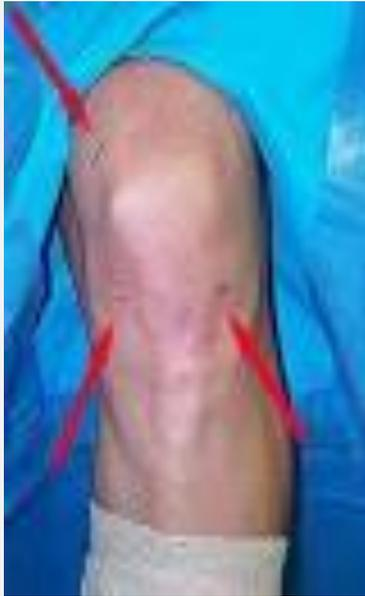

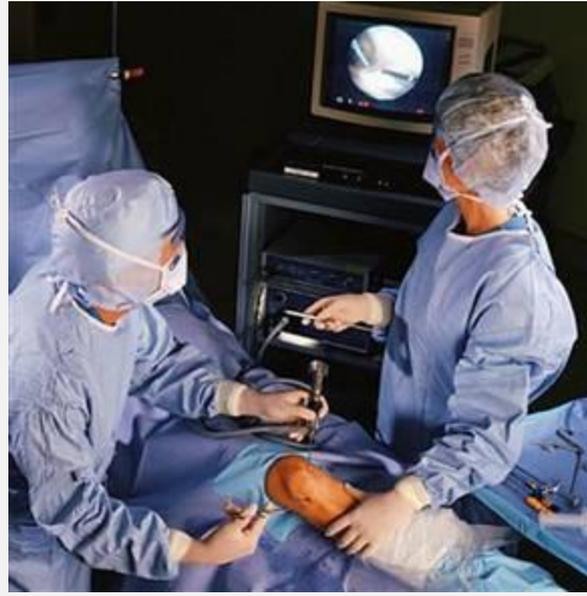

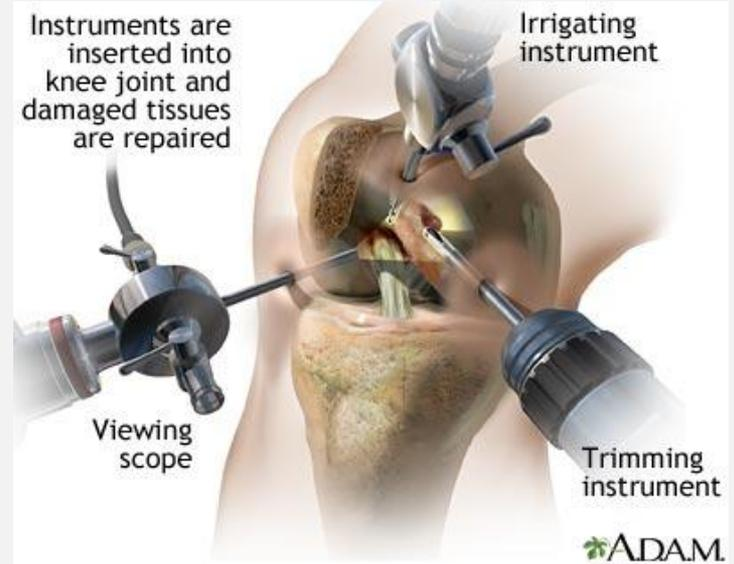

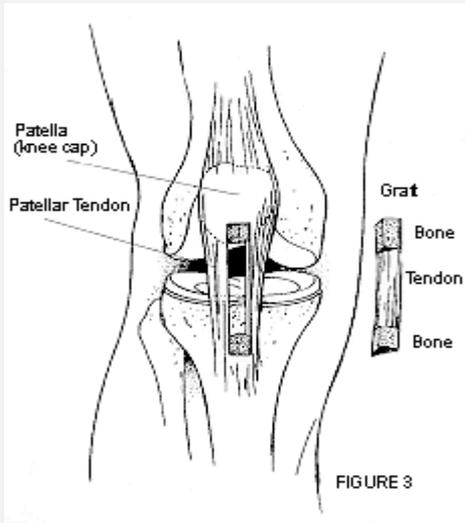

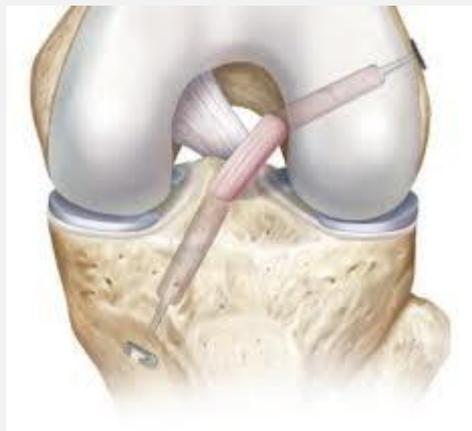

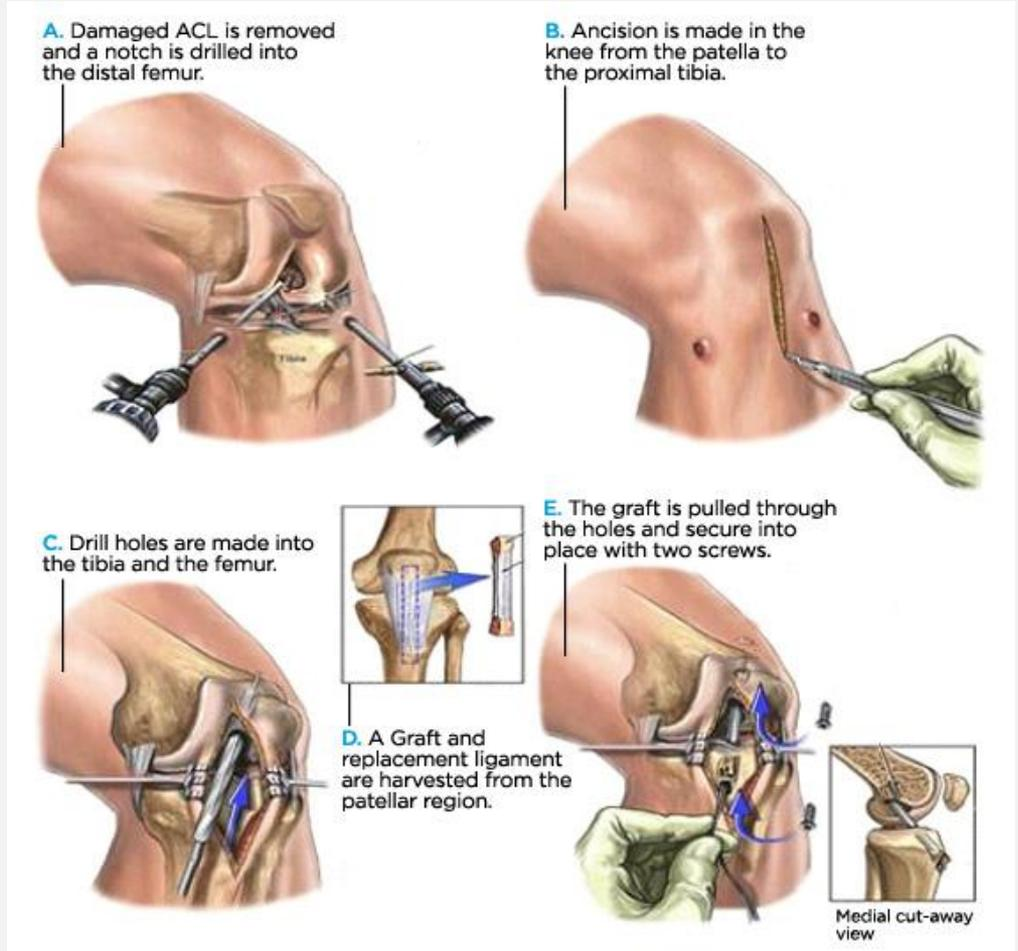

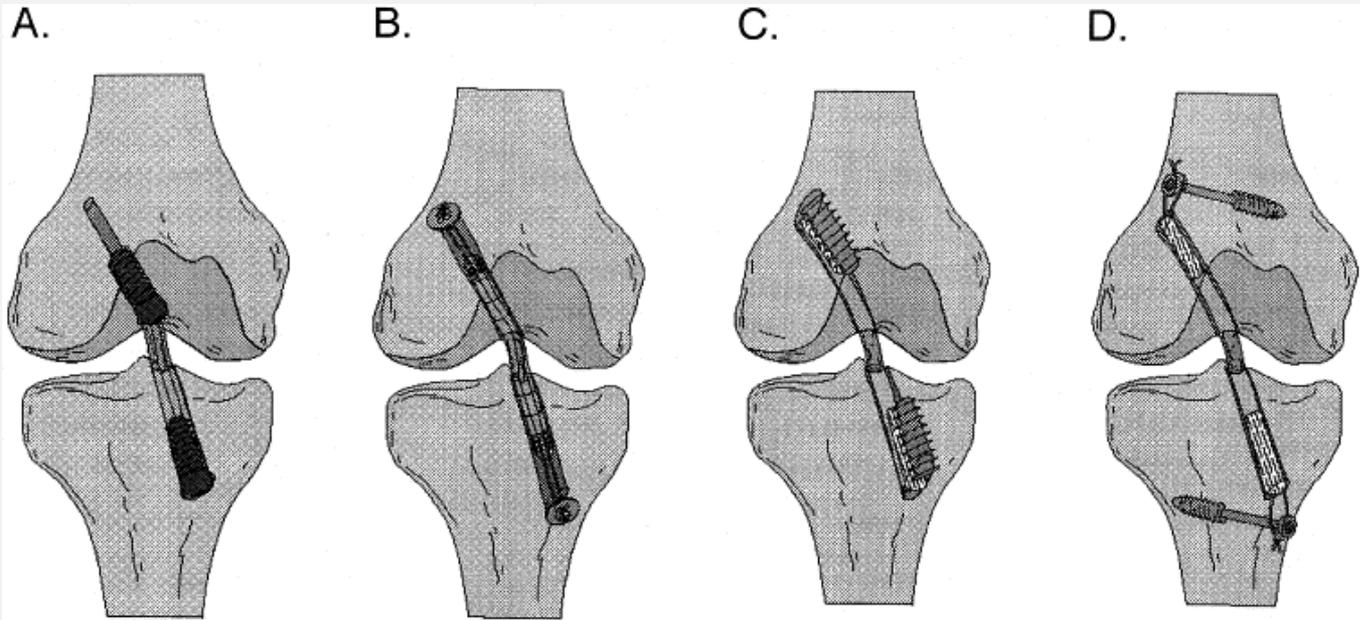

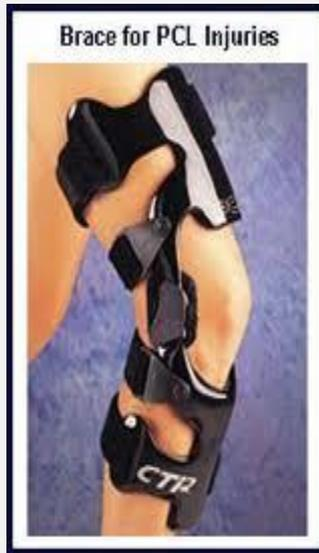

تمزقات الغضاريف الهلالية Meniscus injuries

تحدث:

- عند تطبيق قوة دورانية على الركبة المعطوفة الحاملة لوزن الجسم.
- بسبب بسط مفاجئ للركبة (تمزق قرن أمامي).

أشكال التمزق



الأعراض

- ألم مع عدم تحمل الوزن.
- عجز وظيفي (عدم قدرة على متابعة اللعب).



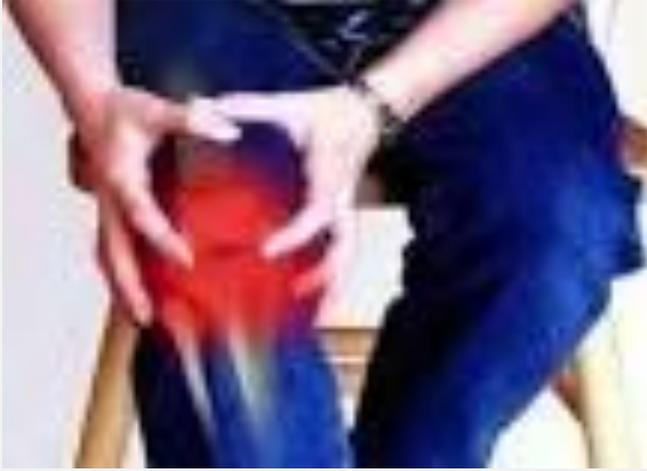

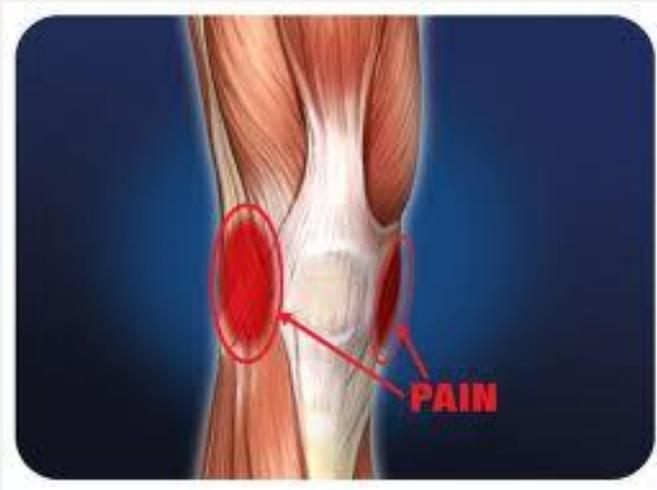

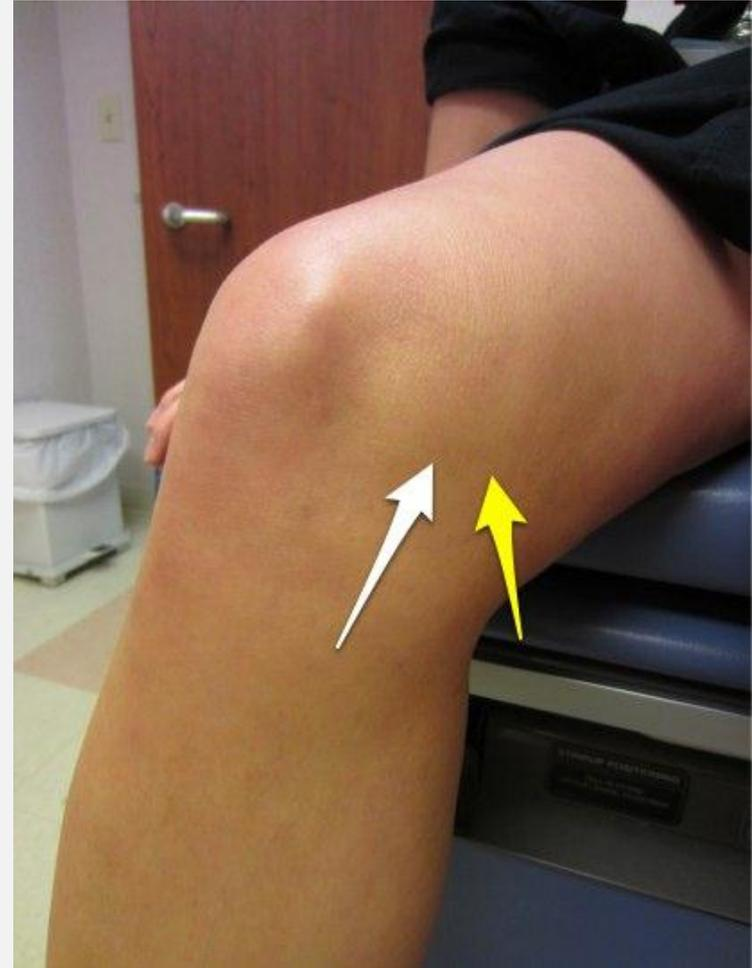

التشخيص

إيجابية اختبار ماك موري (Mac Murray test).

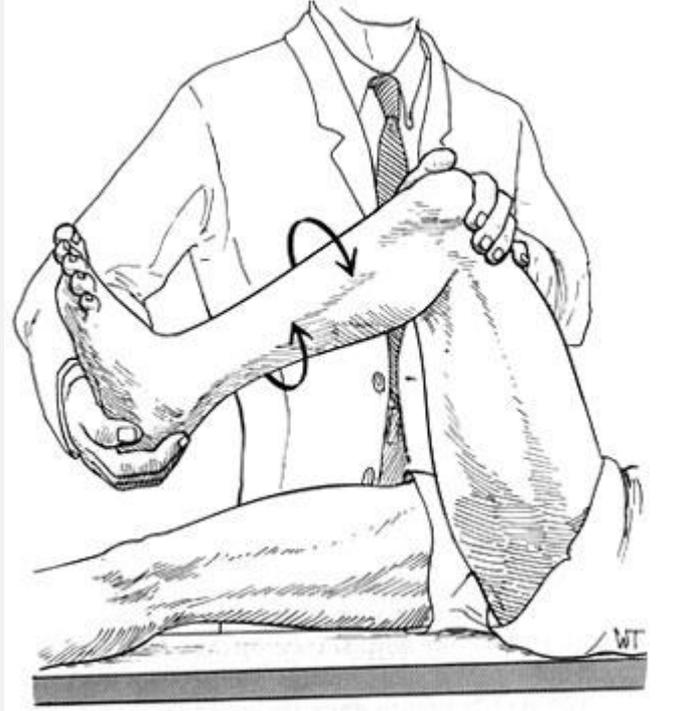

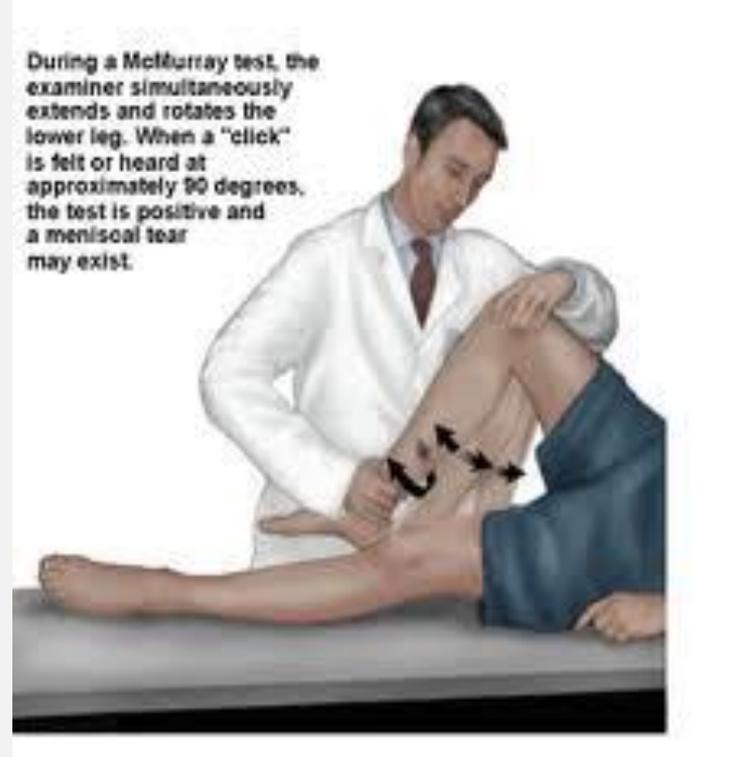

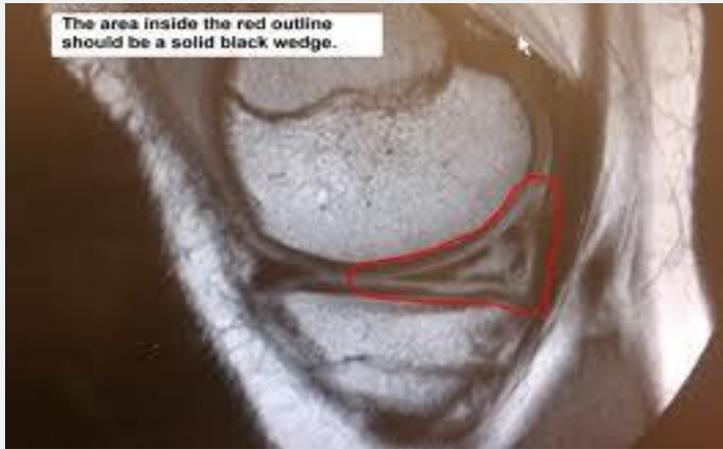

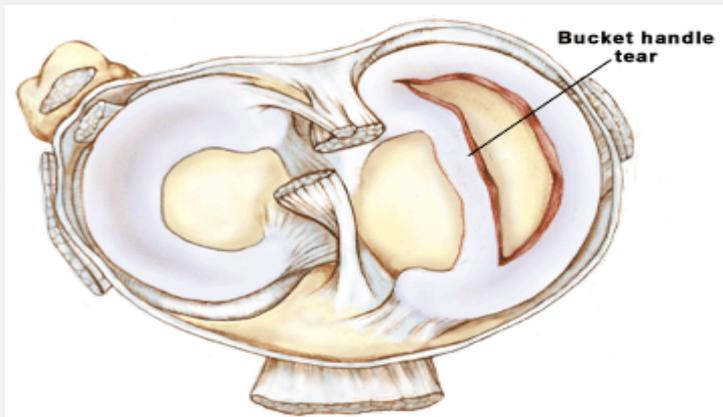

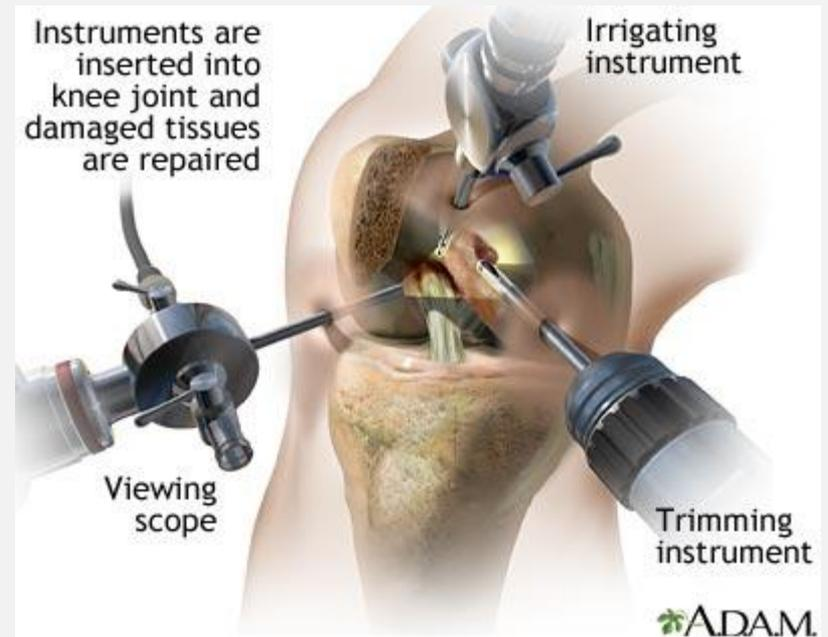

العلاج

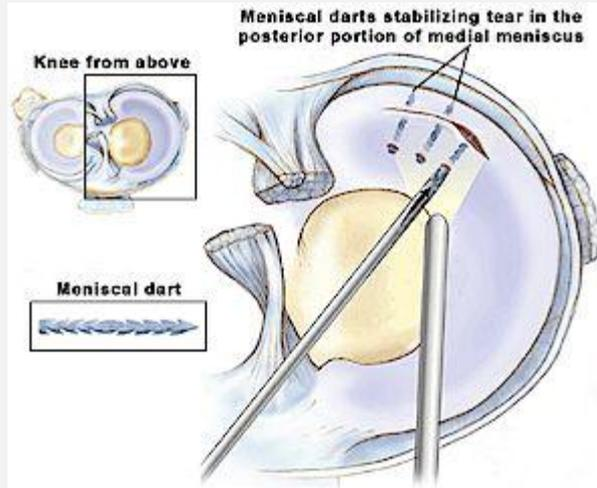

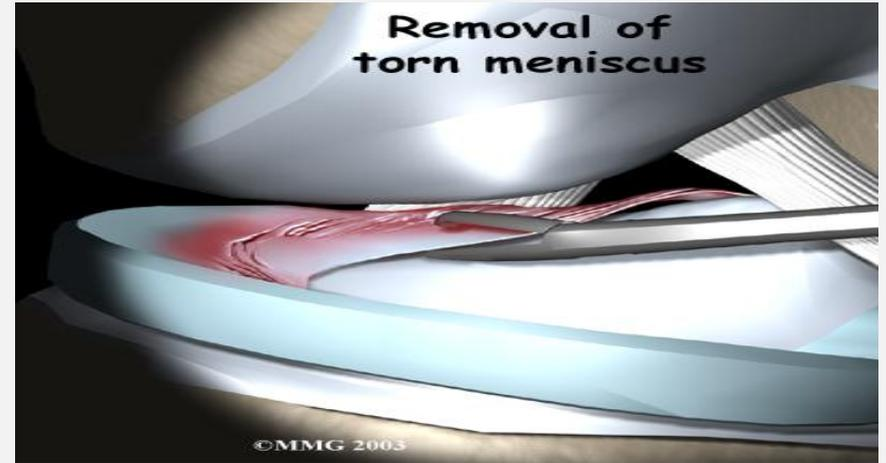

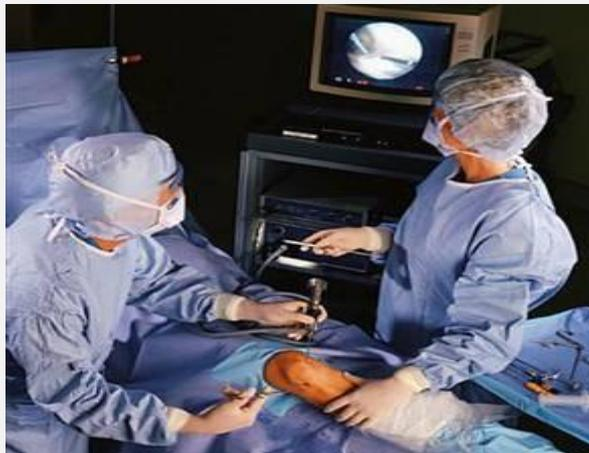

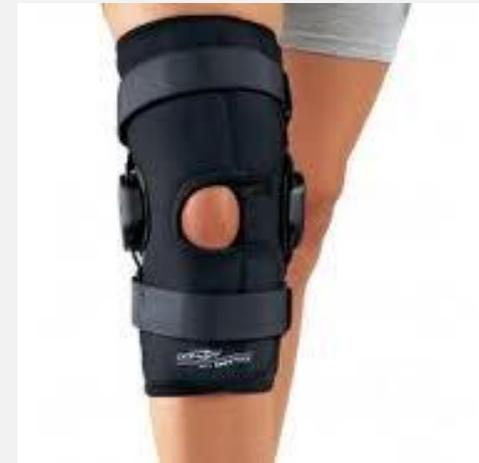

كسور الأضلاع الضنوية





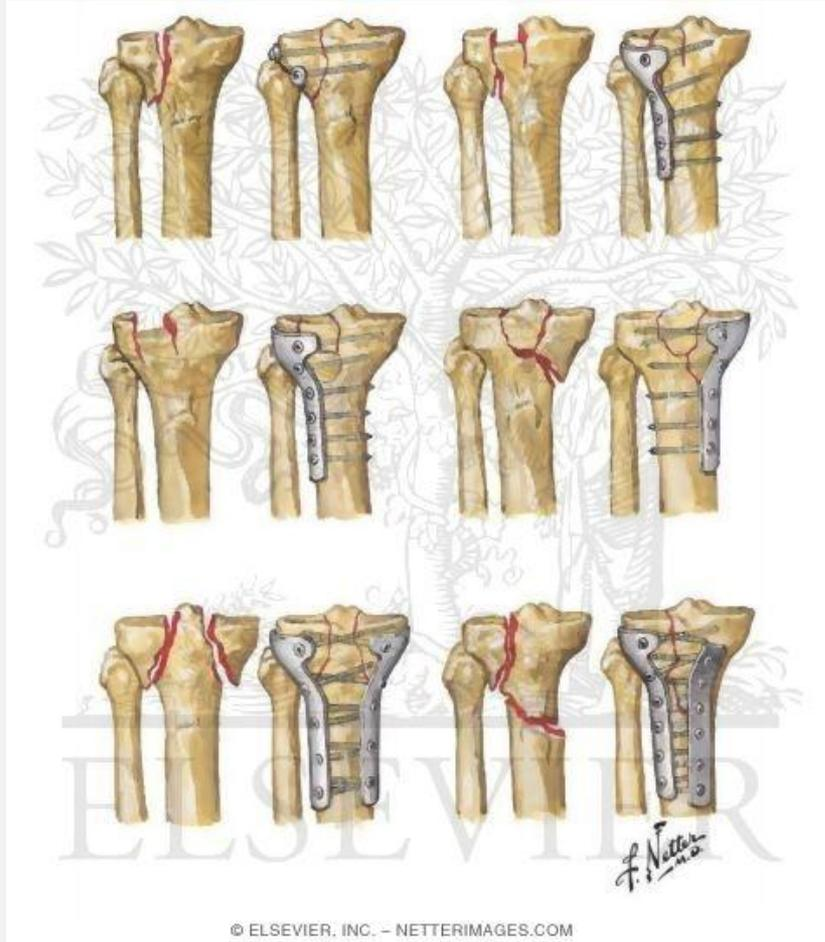

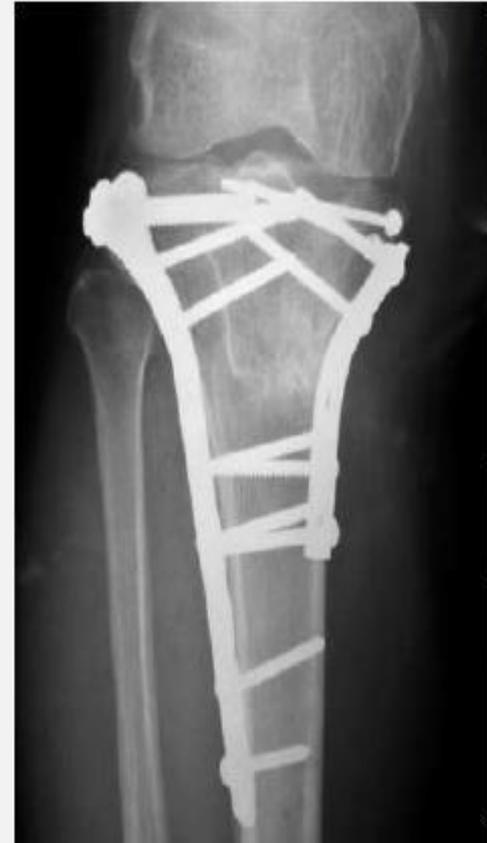

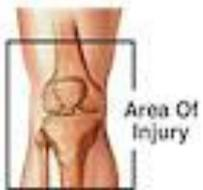

Right Knee Fractures



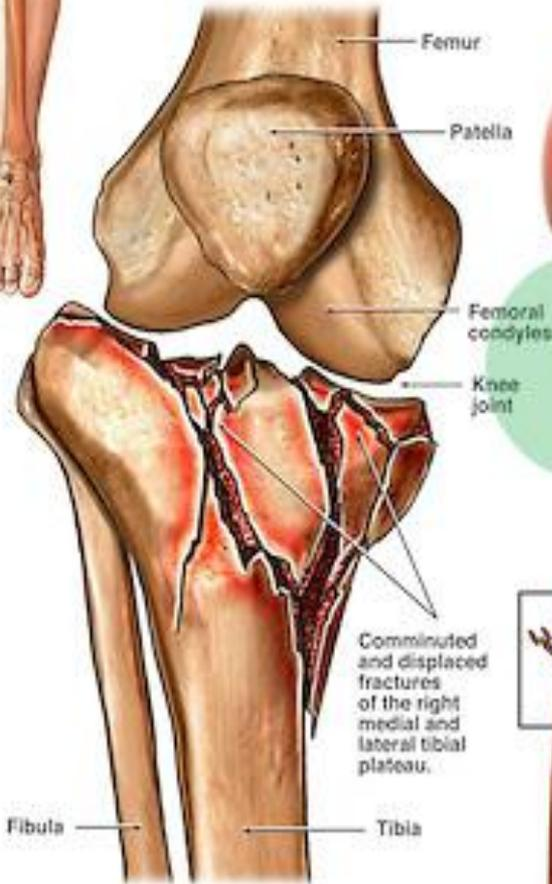

Anterior View Of Right Knee

Surgical Fixation of Fractures

A. An incision is made into the knee exposing the fractures.



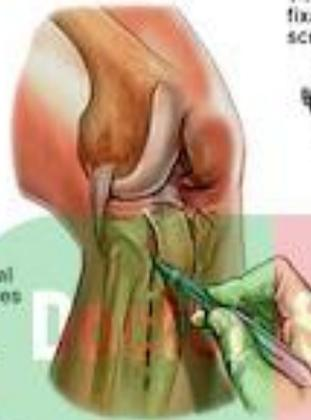

C. A T-plate, screws and bone graft are placed across the fractures for fixation.



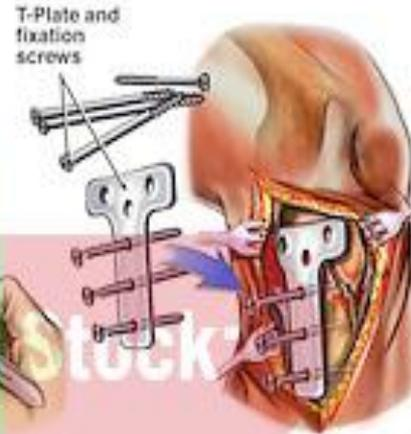

B. A second incision is made into the right hip to harvest bone graft from the pelvic crest.



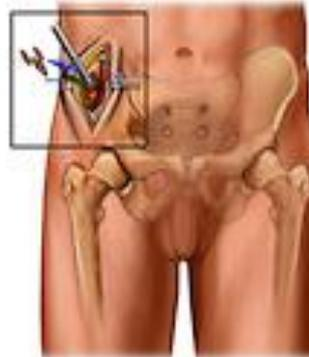

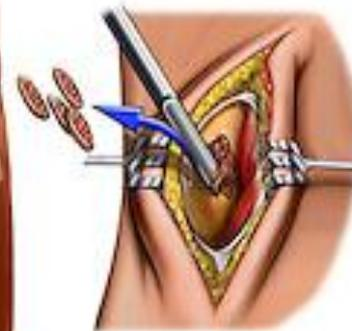

Post-Operative Fixation



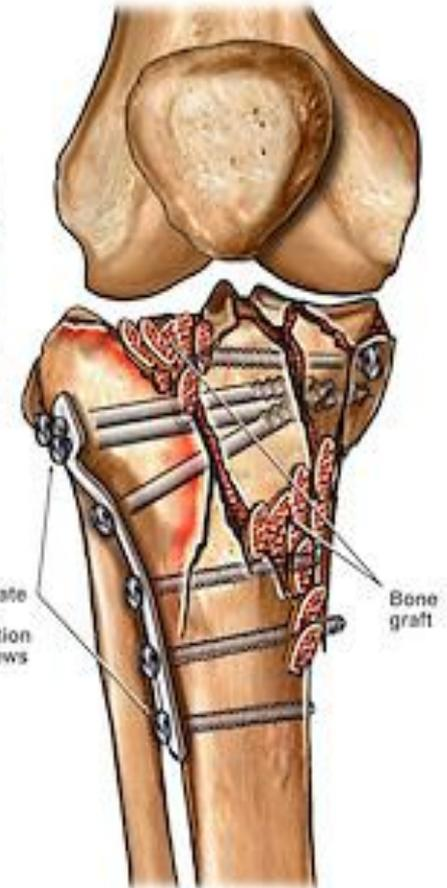

كسور الساق

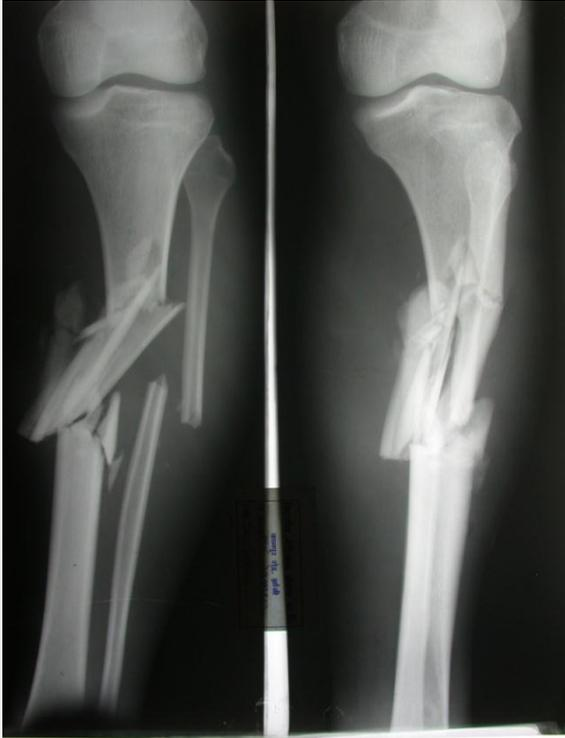

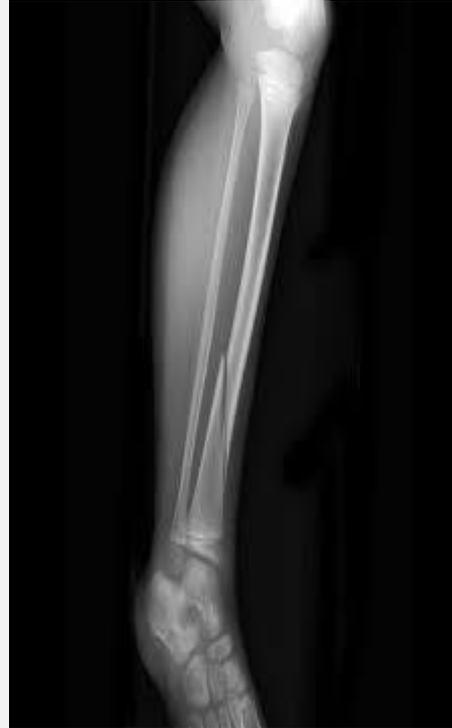

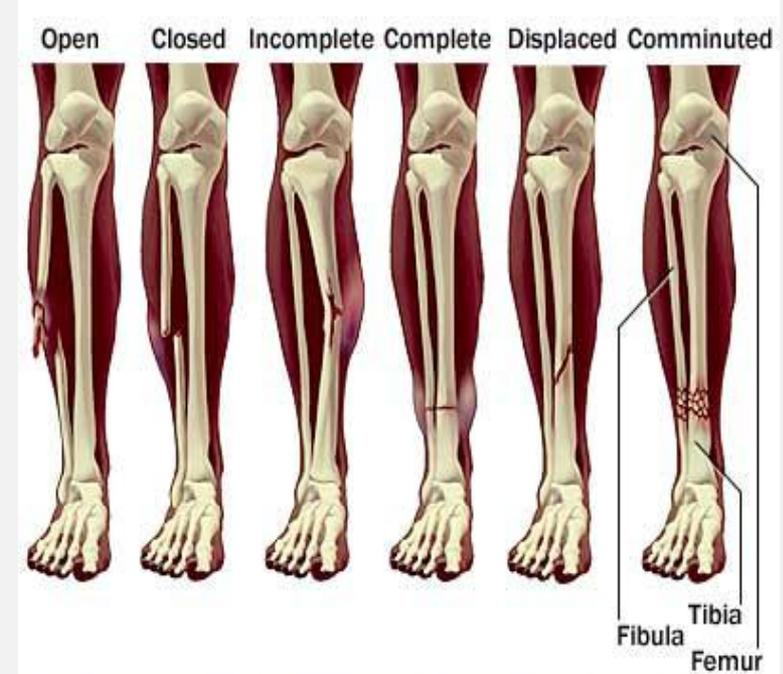

© Mayo Foundation for Medical Education and Research. All rights reserved.

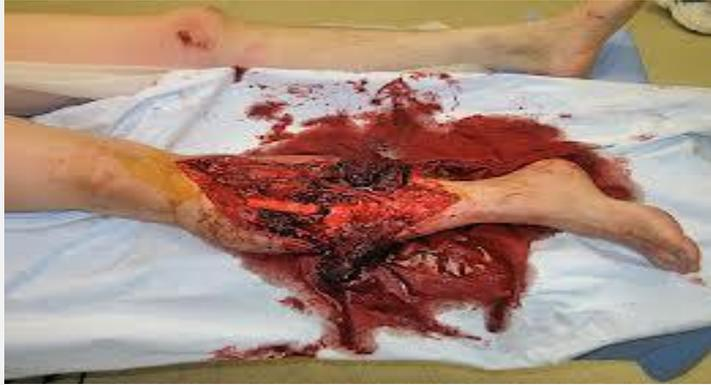

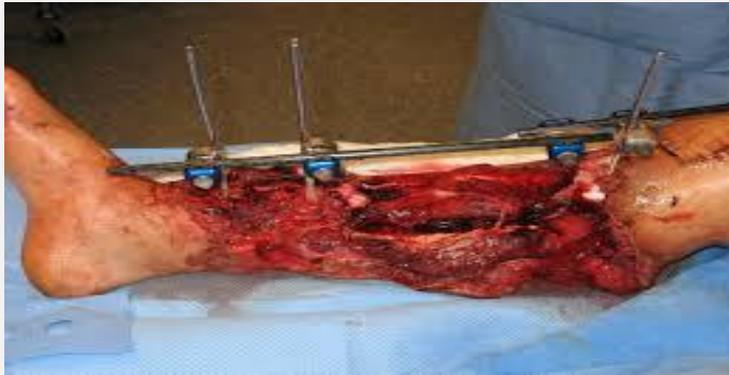

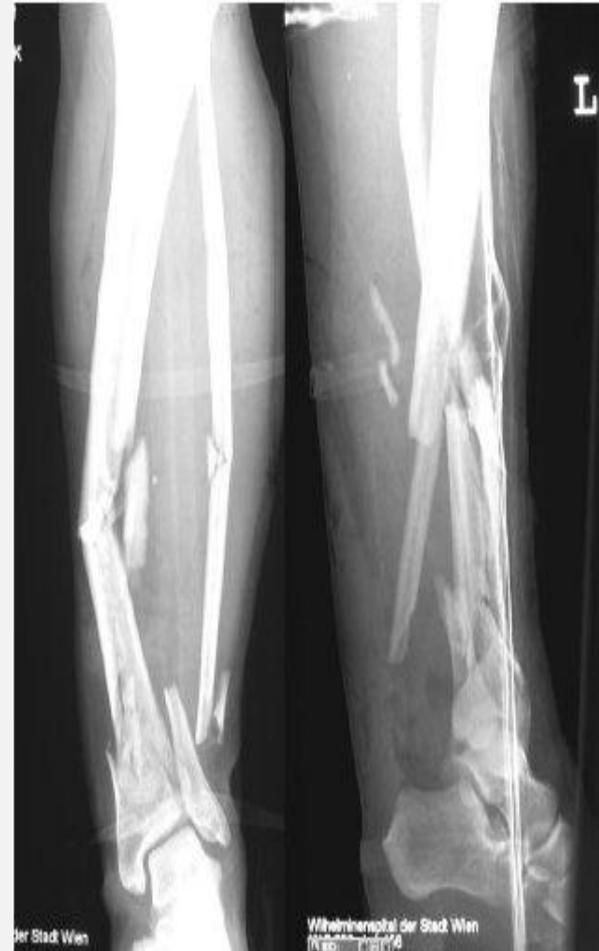

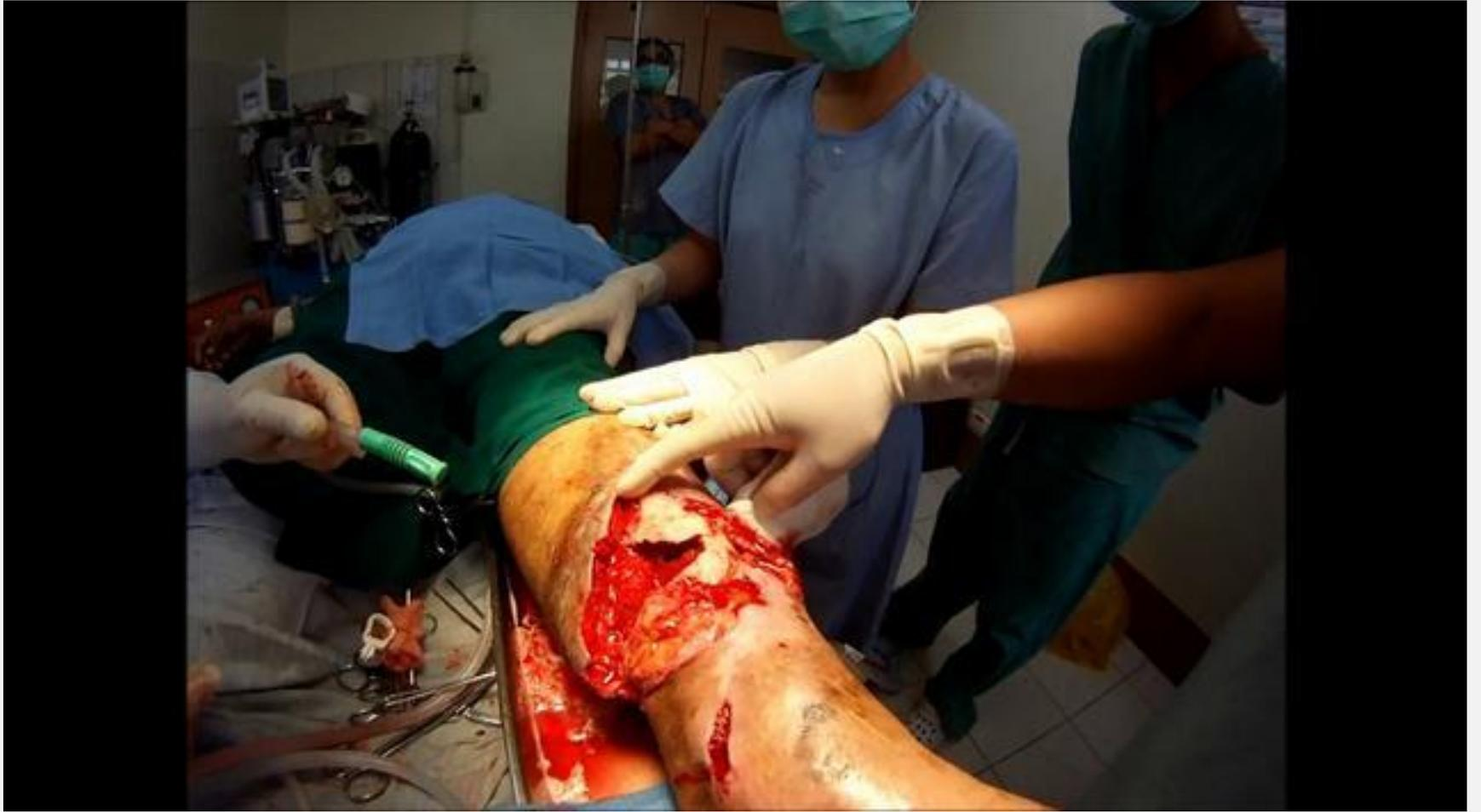

Lower Leg Fractures (Broken Tibia and Fibula) with Surgical Fixation

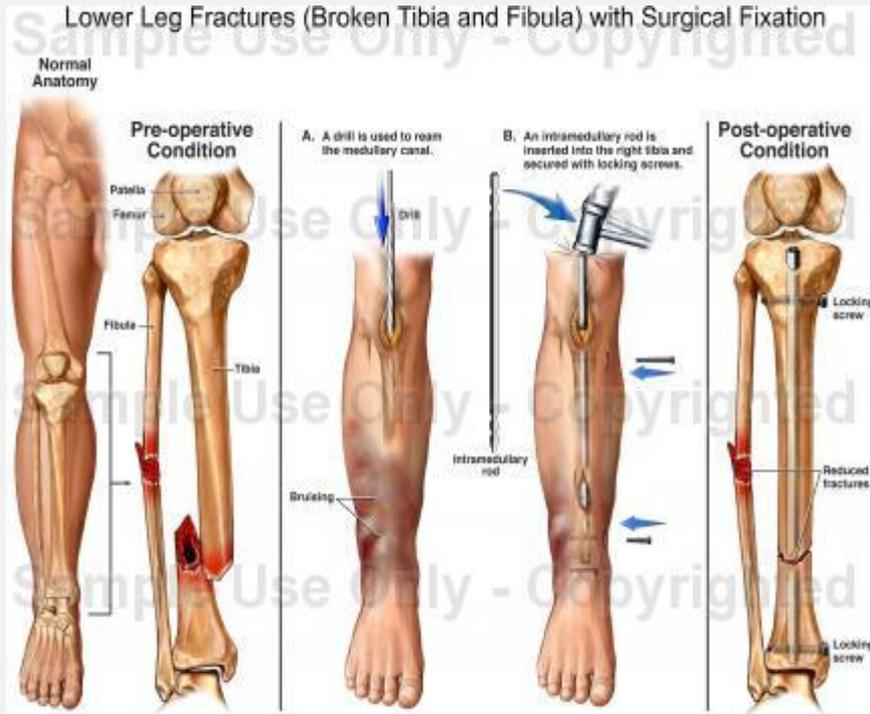

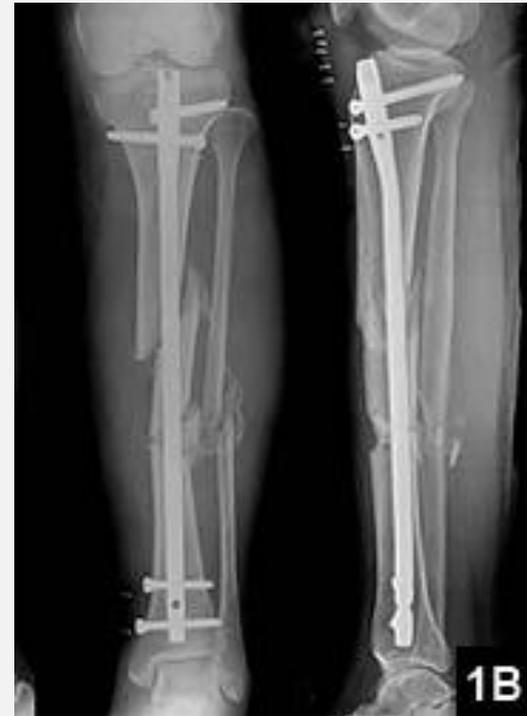

كسور أسفل الساق Pilon Fracture

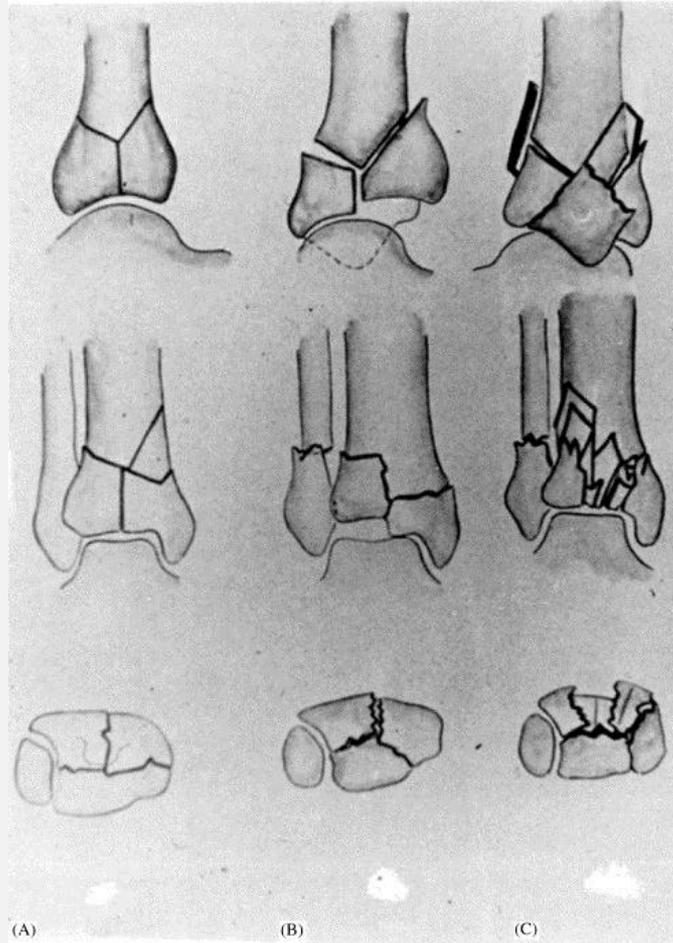

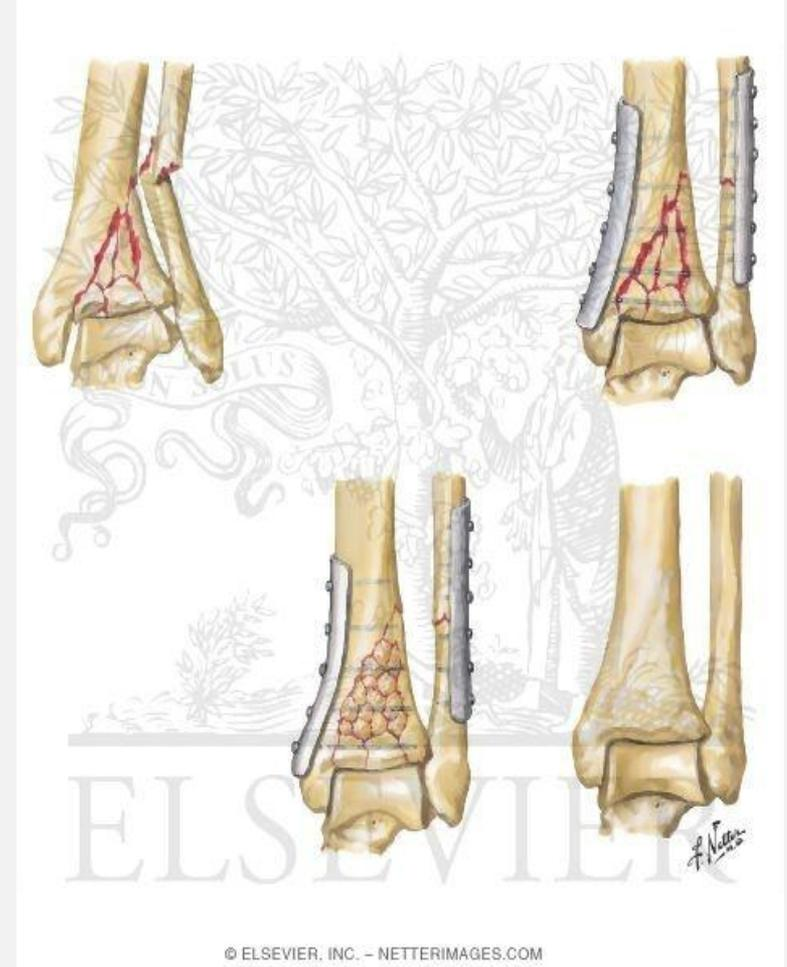

كسور الأكتعاب



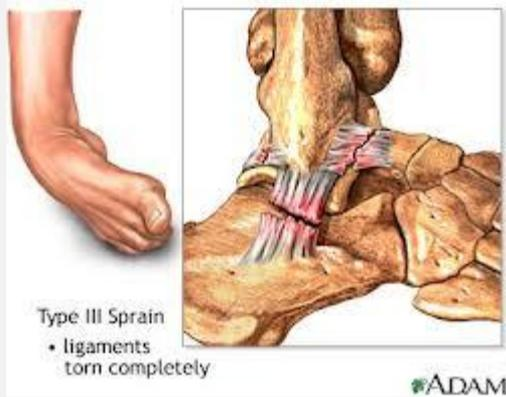

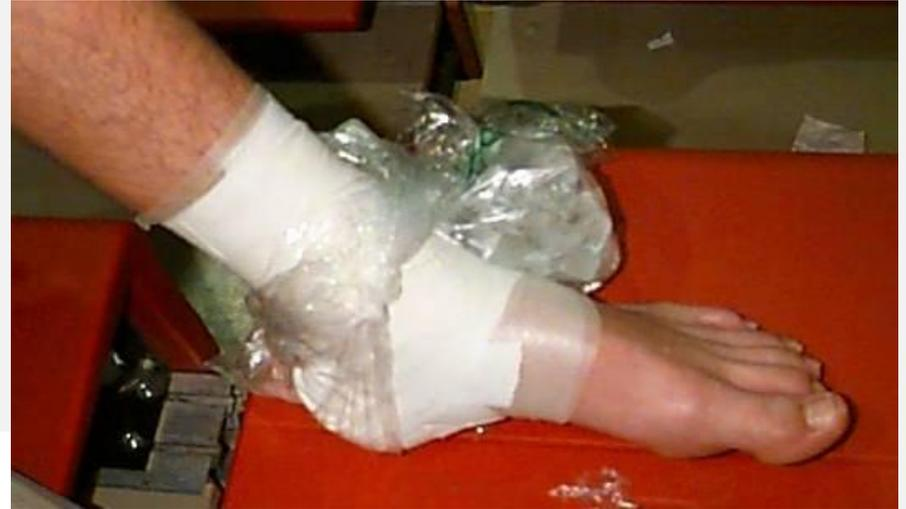

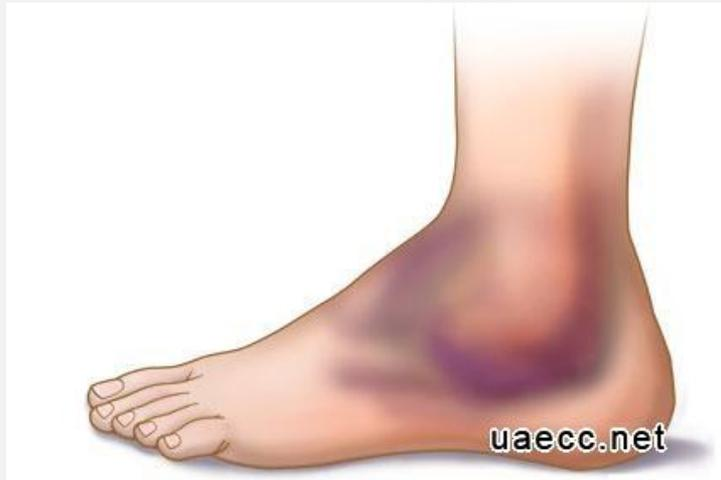

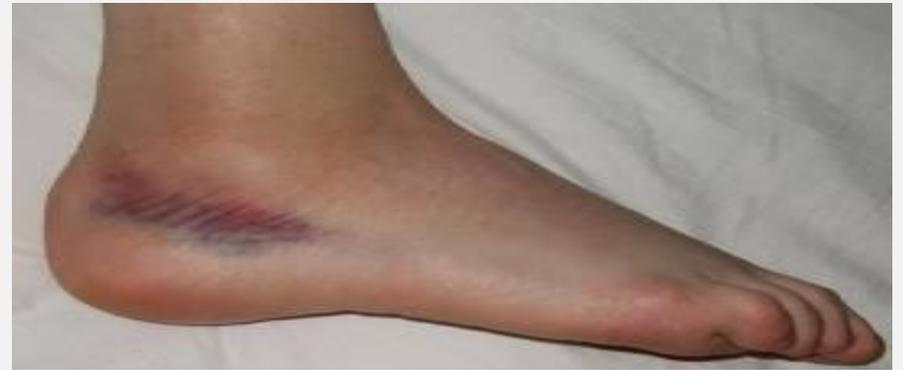

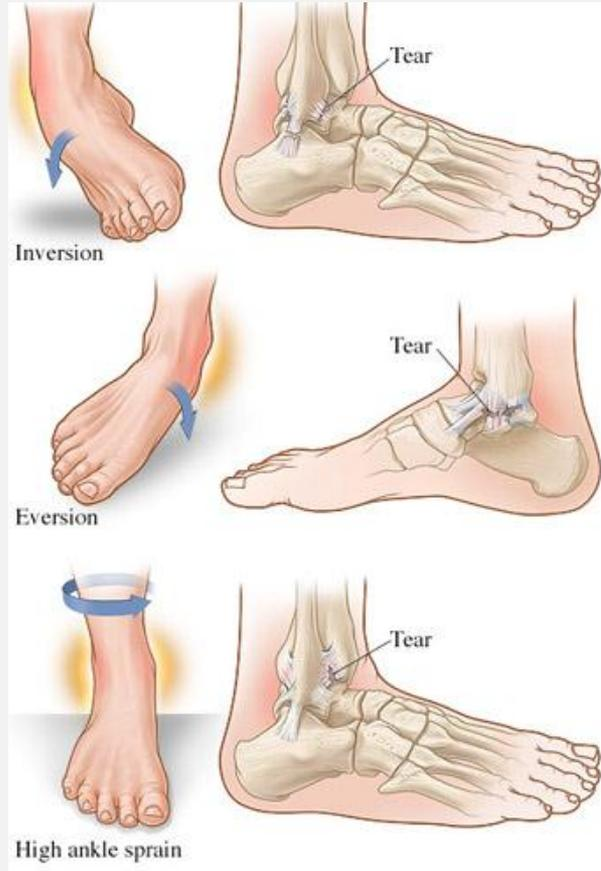

Lauge-Hansen Classification of Ankle Fractures



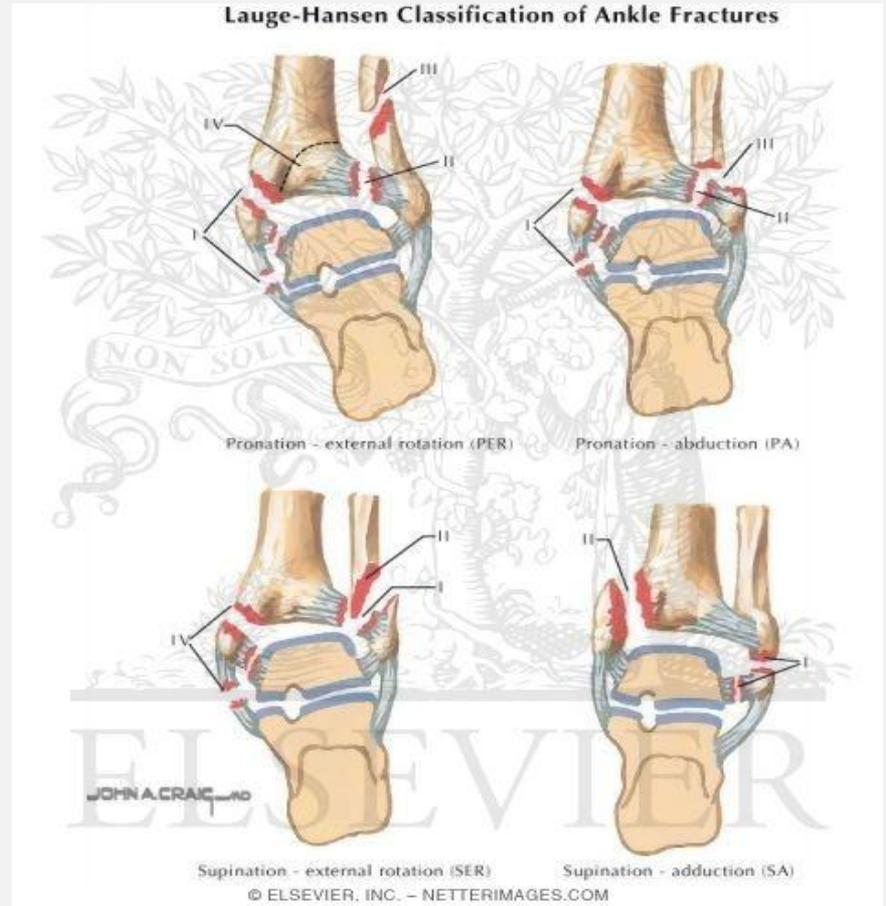

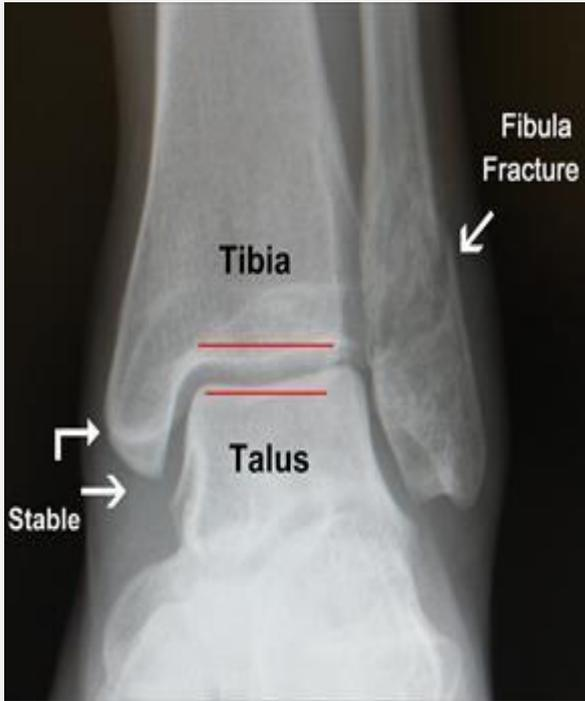

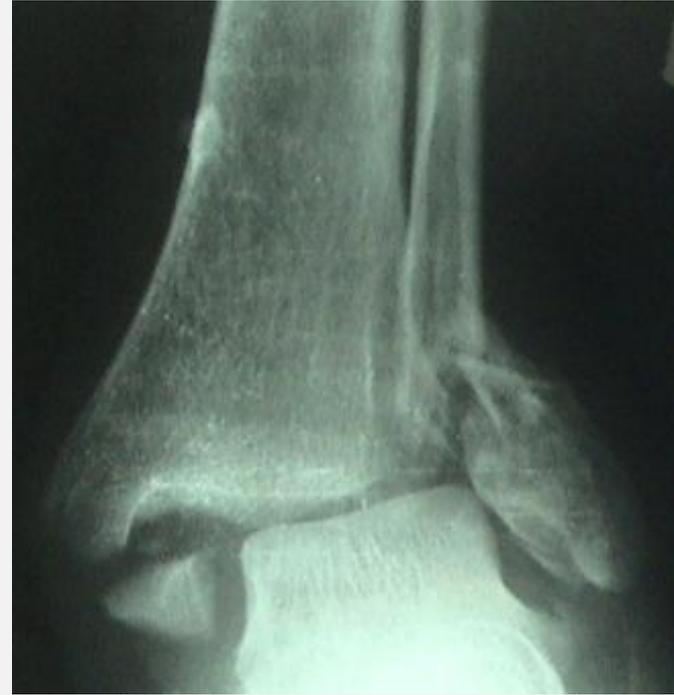

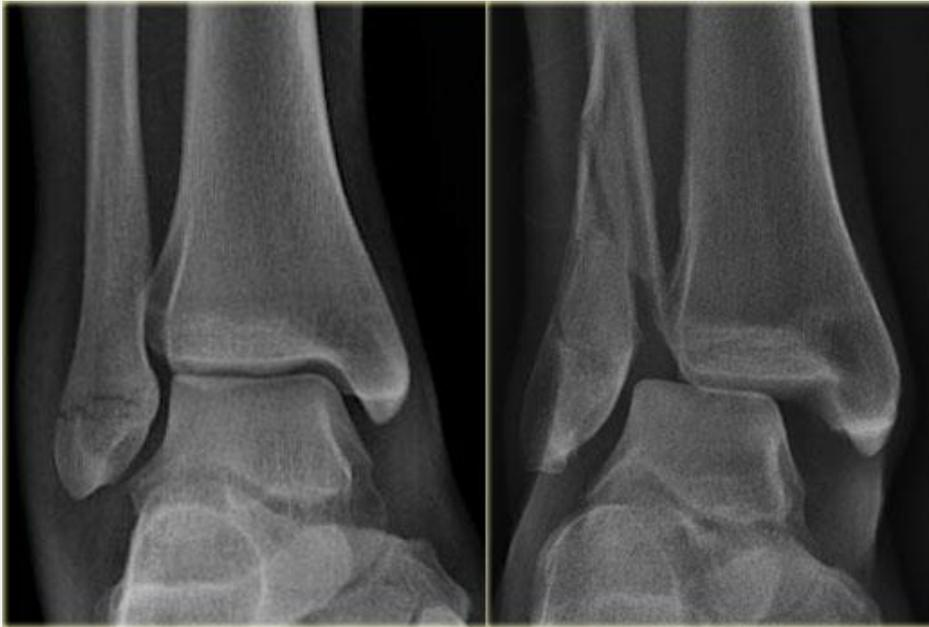

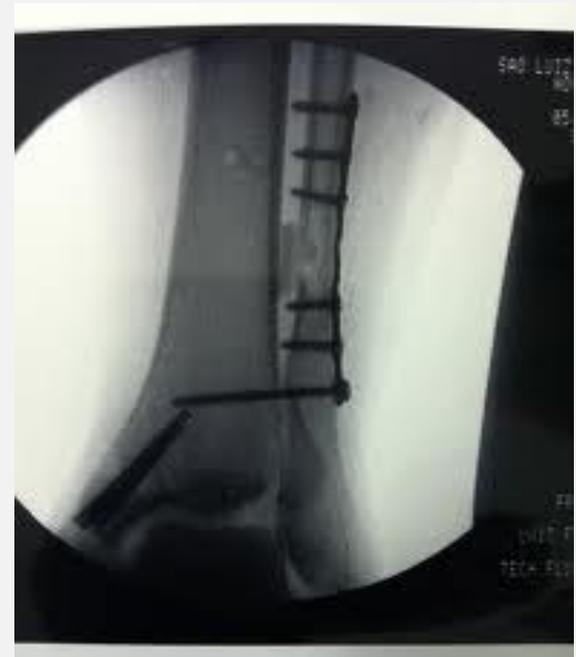

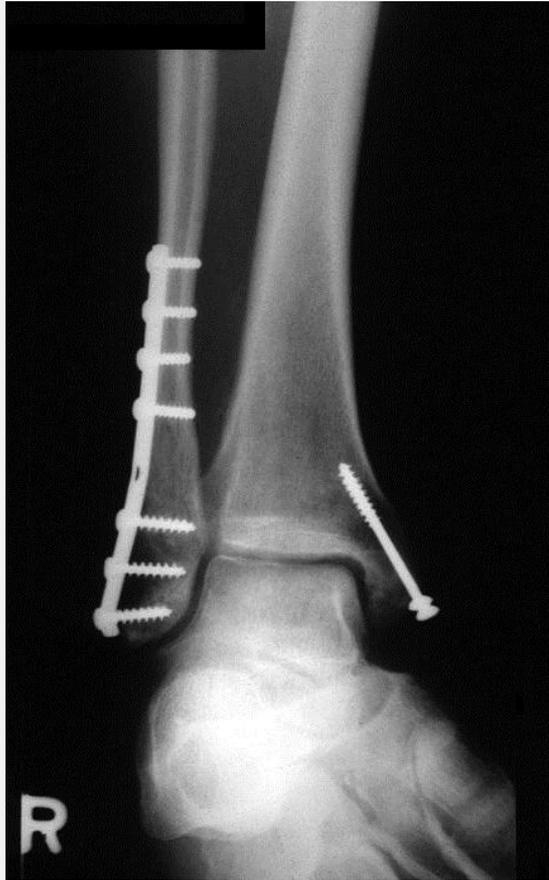

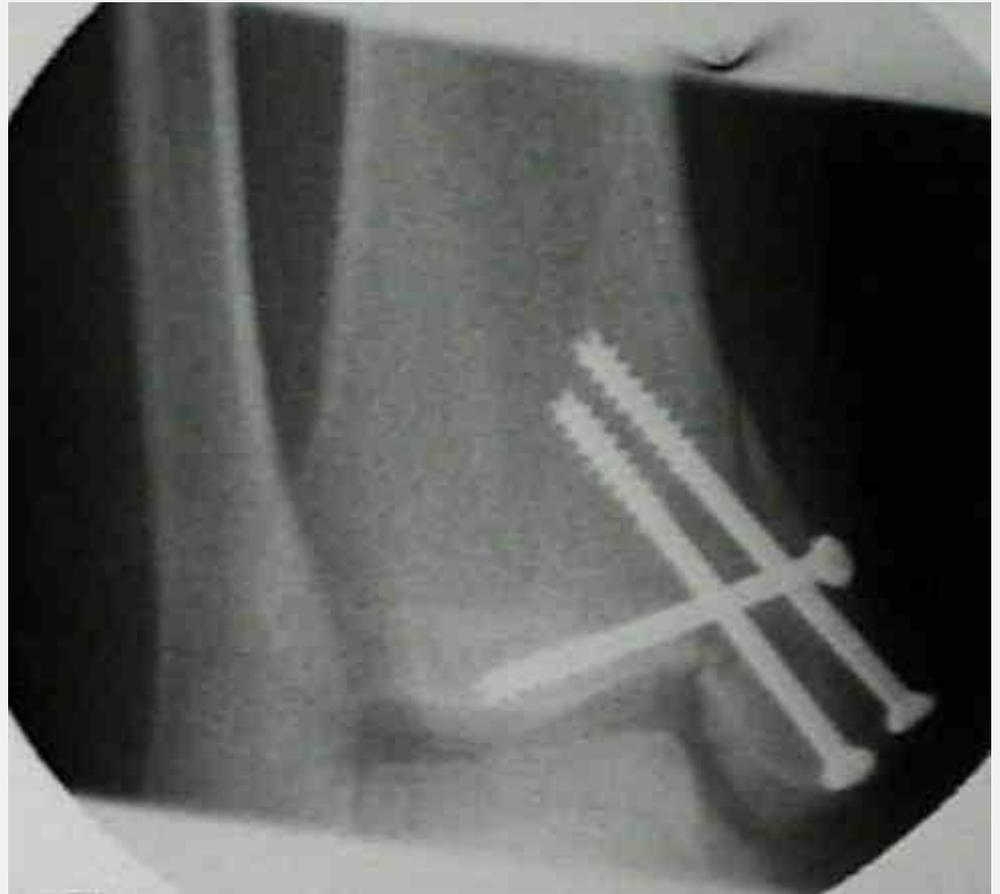

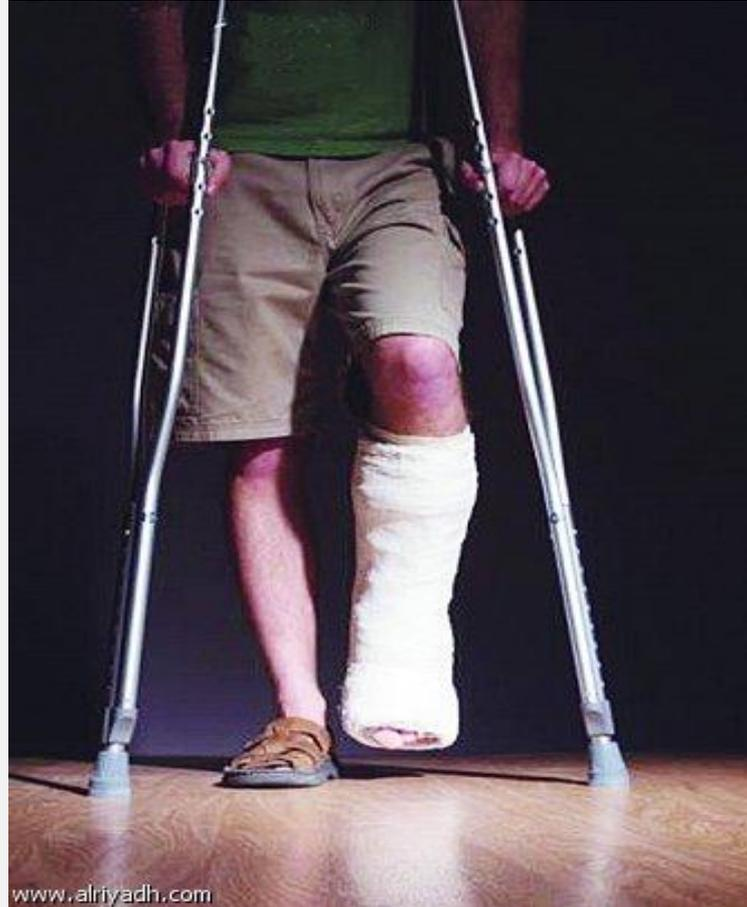

Fracture of calcaneus



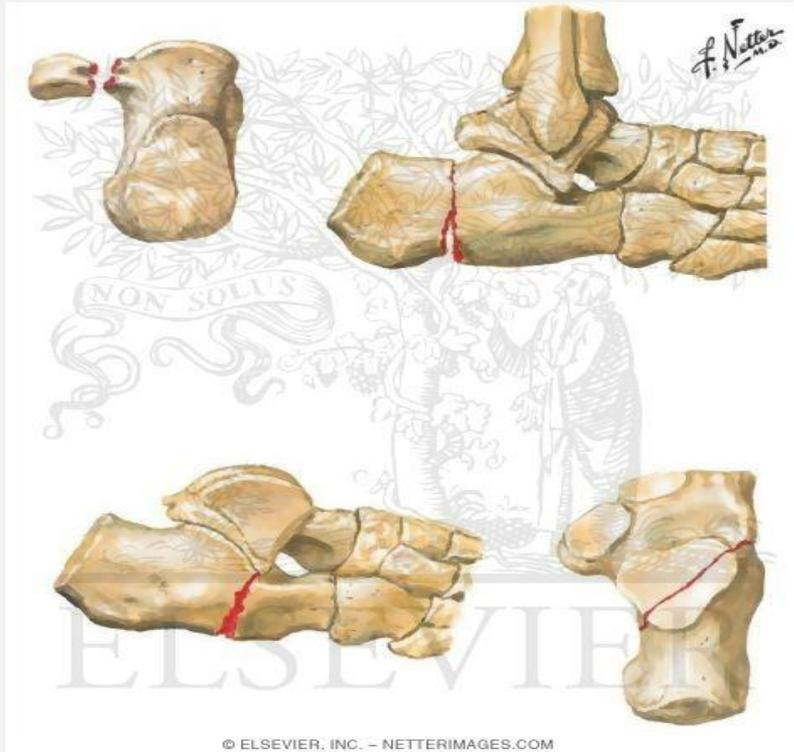

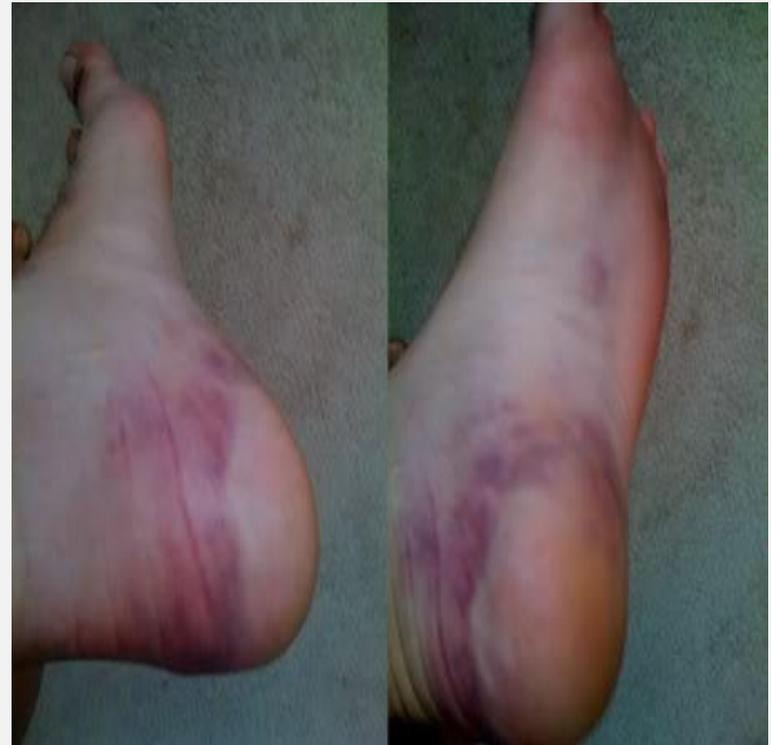

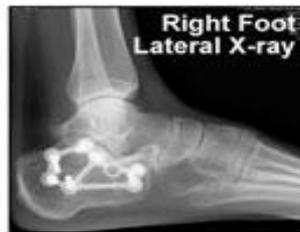

Postoperative Appearance of [REDACTED]'s Fractures



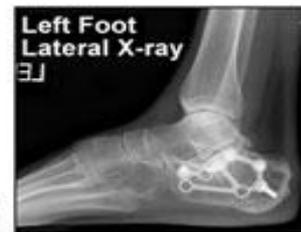

Lateral View of
Right Foot

Lateral View of
Left Foot

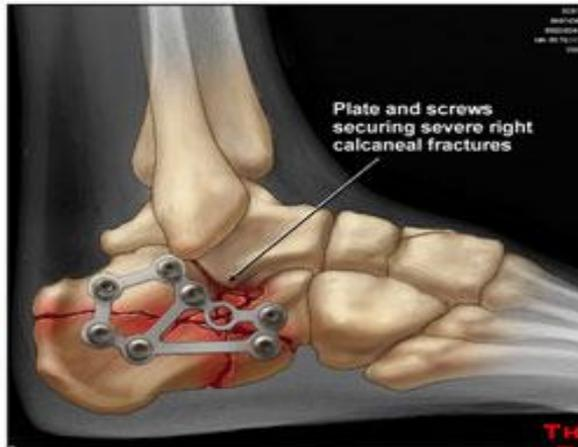

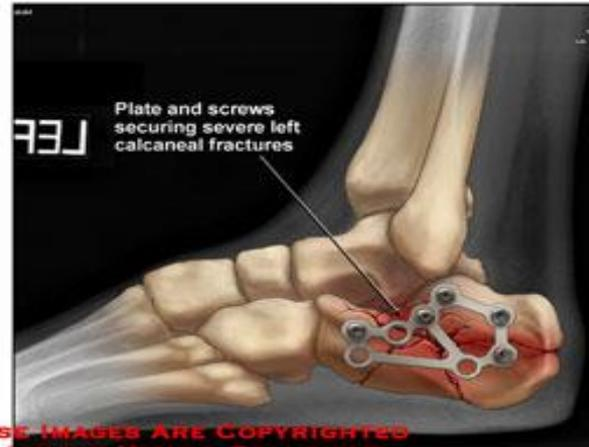

THESE IMAGES ARE COPYRIGHTED
BY AMICUS VISUAL SOLUTIONS.
COPYRIGHT LAW ALLOWS A \$150,000
PENALTY FOR UNAUTHORIZED USE.
CALL 1-877-303-1952 FOR LICENSE.

© 2007 Amicus Visual Solutions

talus





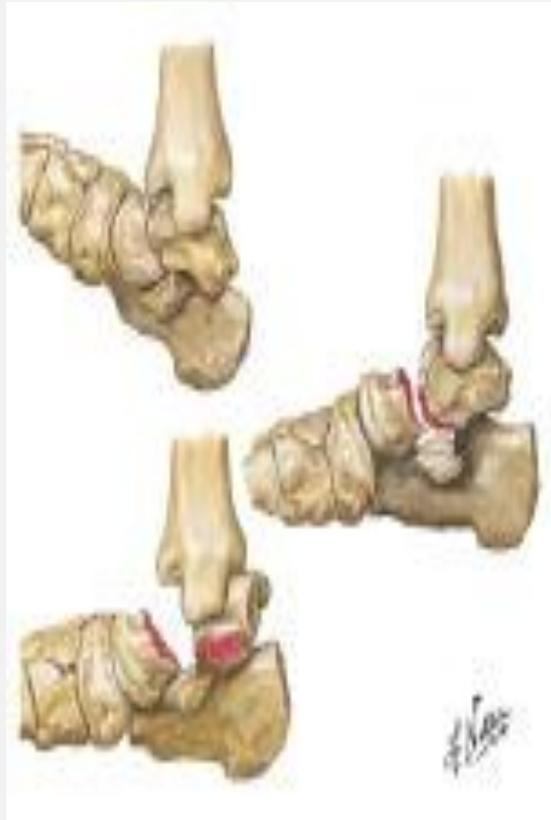

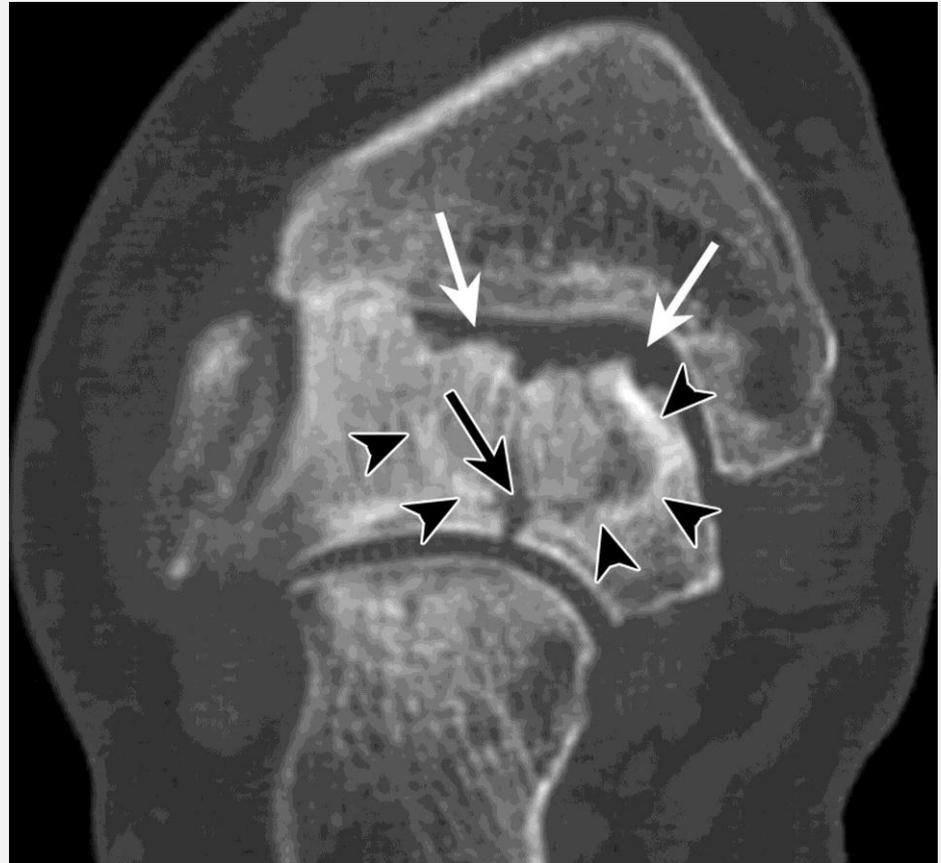

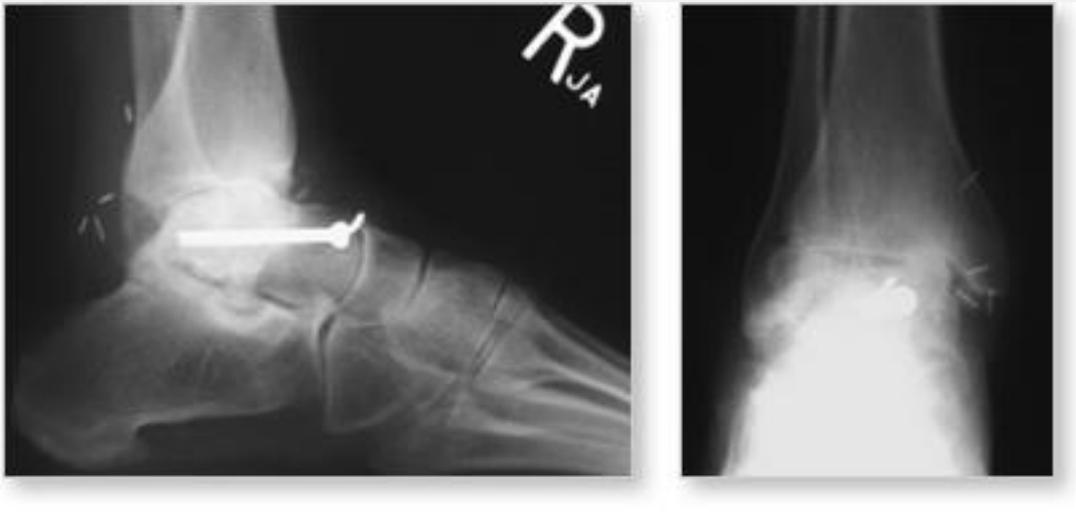

Lisfranc fracture dislocation



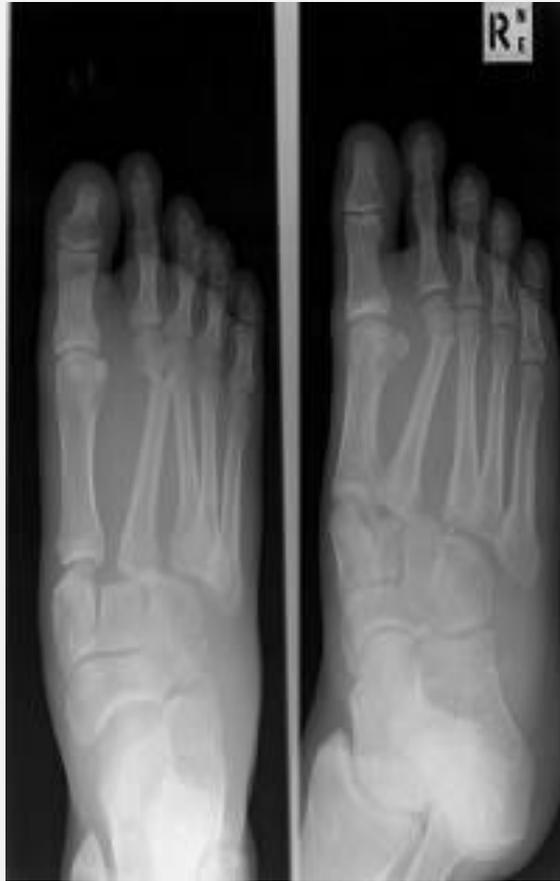

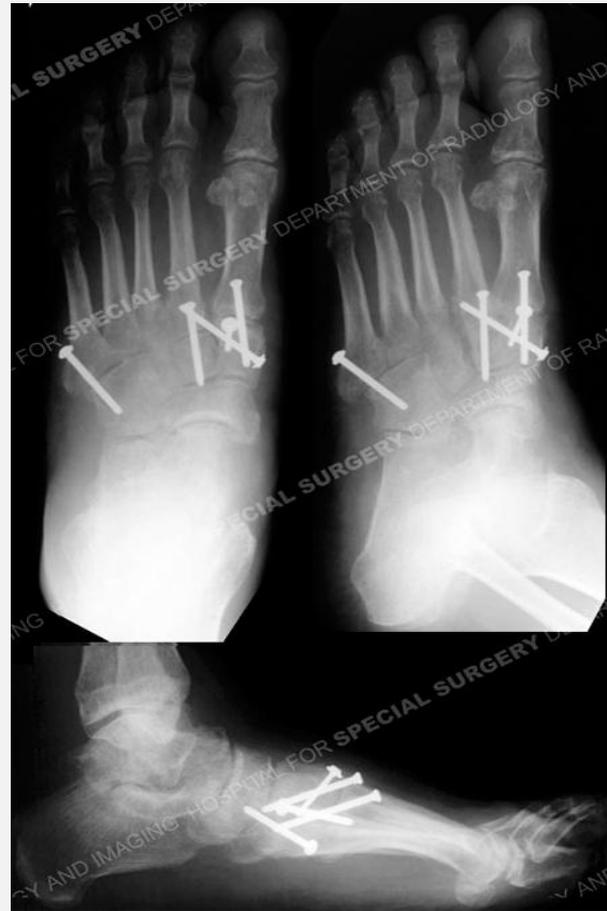

Lisfranc fracture dislocation



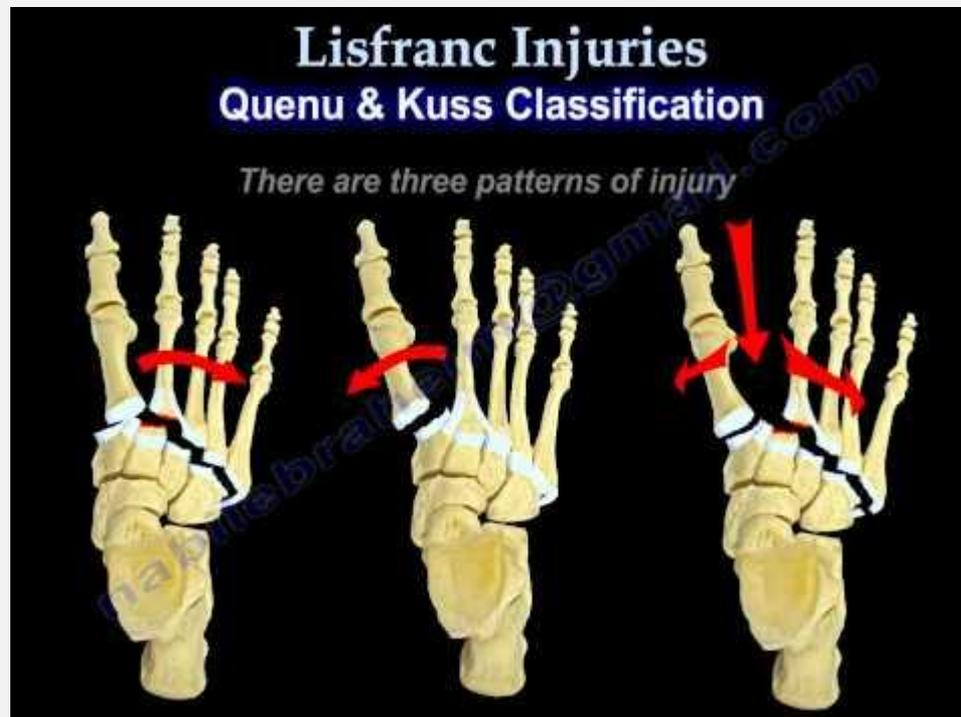

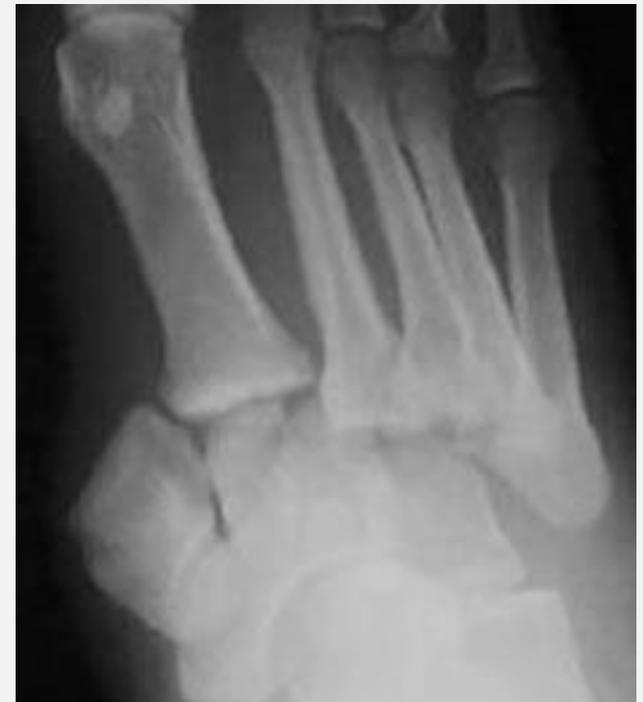

كسور الامشاط و السلاميات

The Lisfranc's Fracture Equivalent



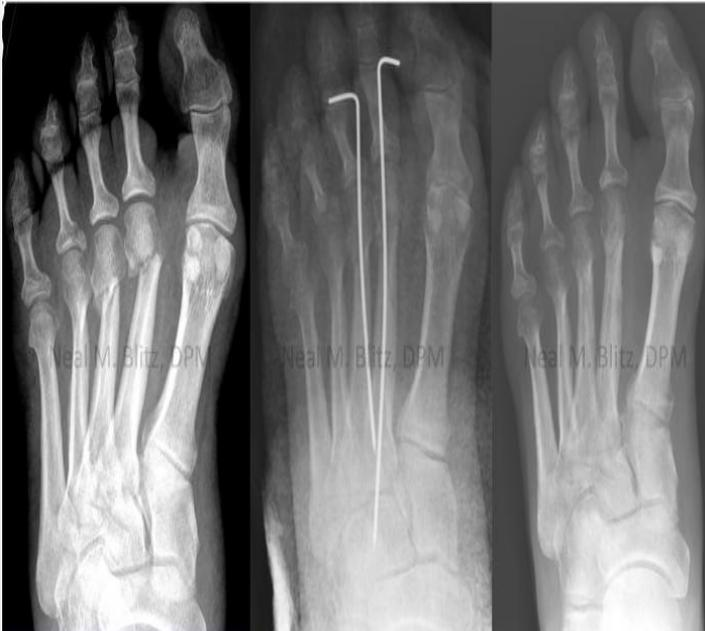

Injury Films

ORIF of Met fx's Only

3mo - 1st IMS Diastasis



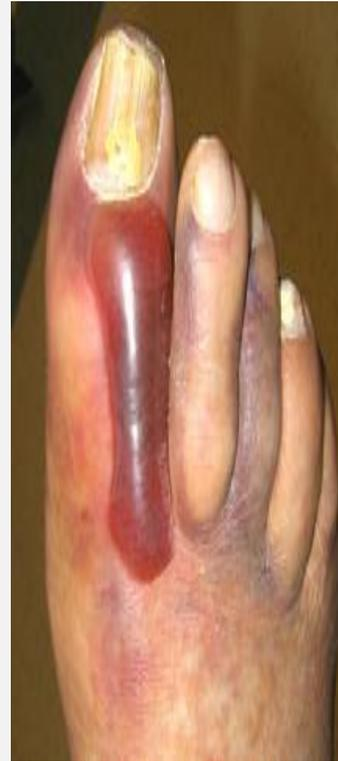

bluegal@juno.com

